Learning Objectives

- Muscle groups of upper limb
- Innervation of flexor, extensor compartment of arm and forearm
- Predominant nerve supply in opposition of thumb
- Lumbricals, innervation and action(Hand Grip)

Muscles of Upper Limb



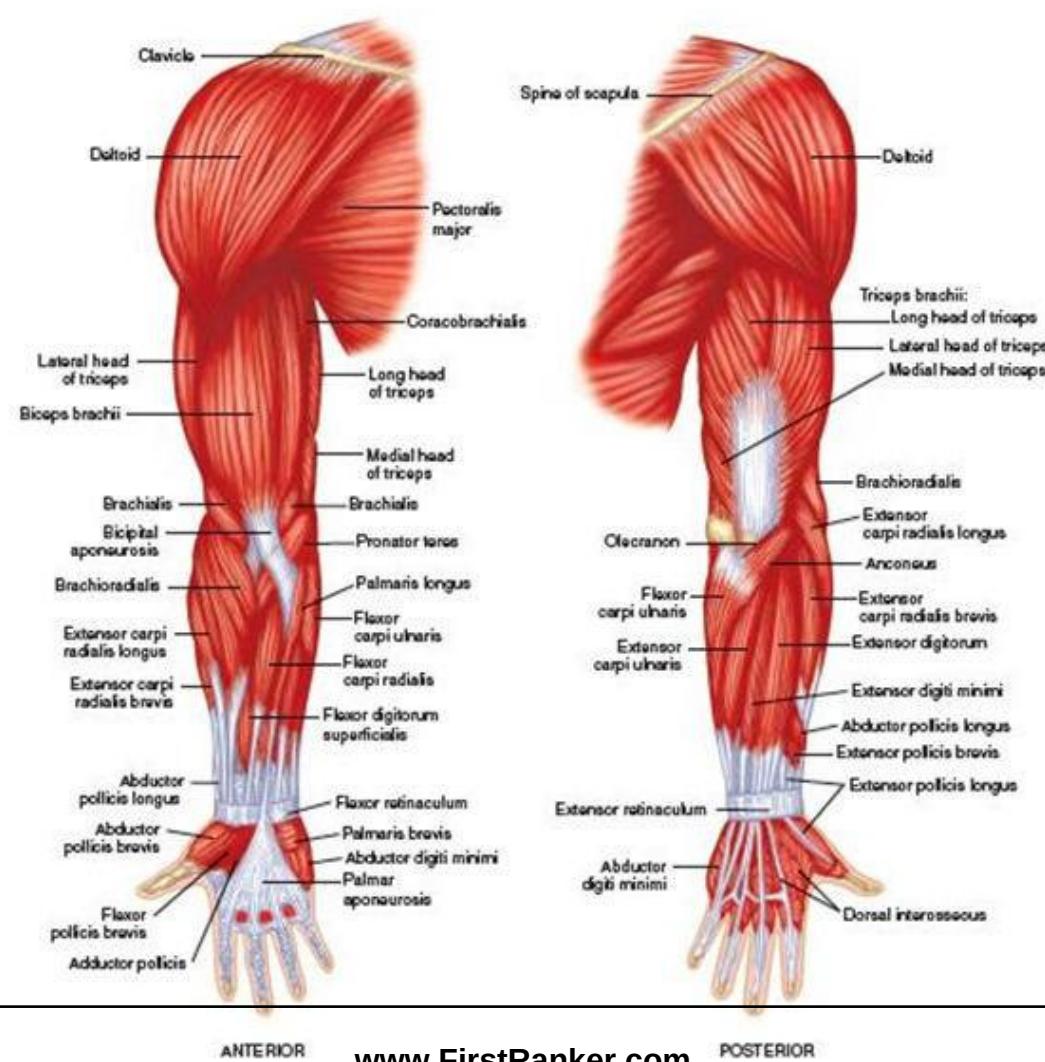

Muscles of Arm



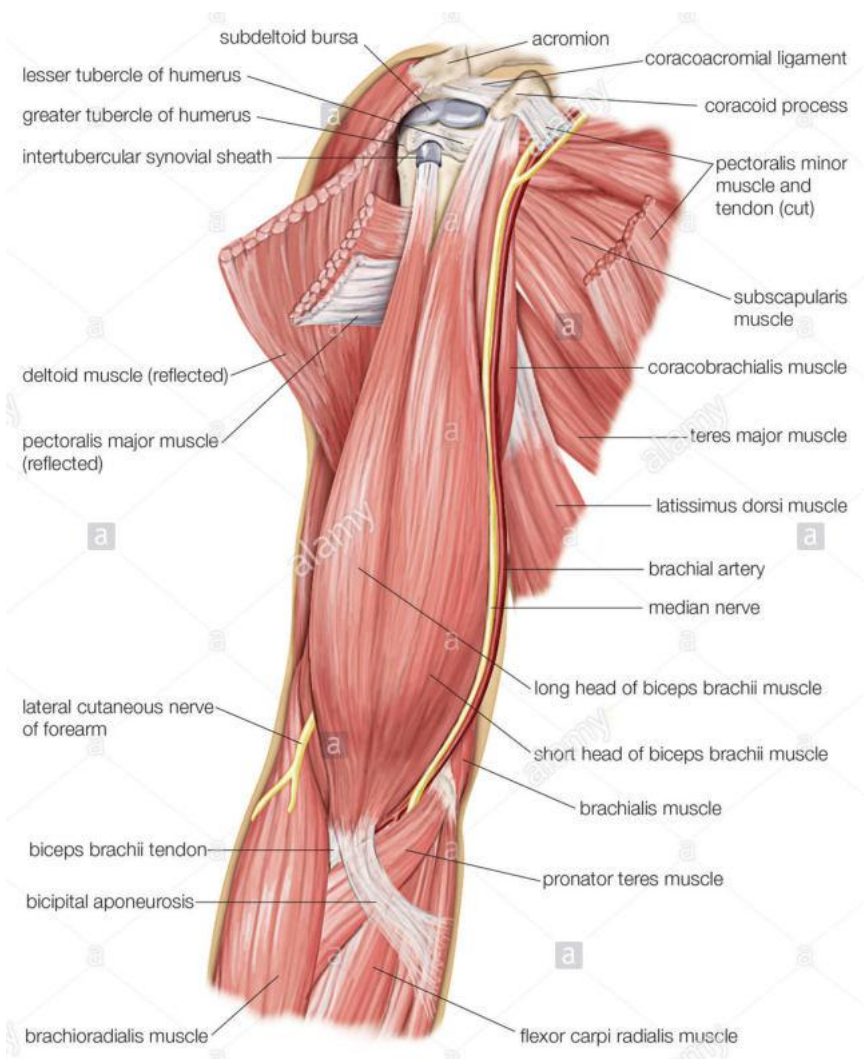

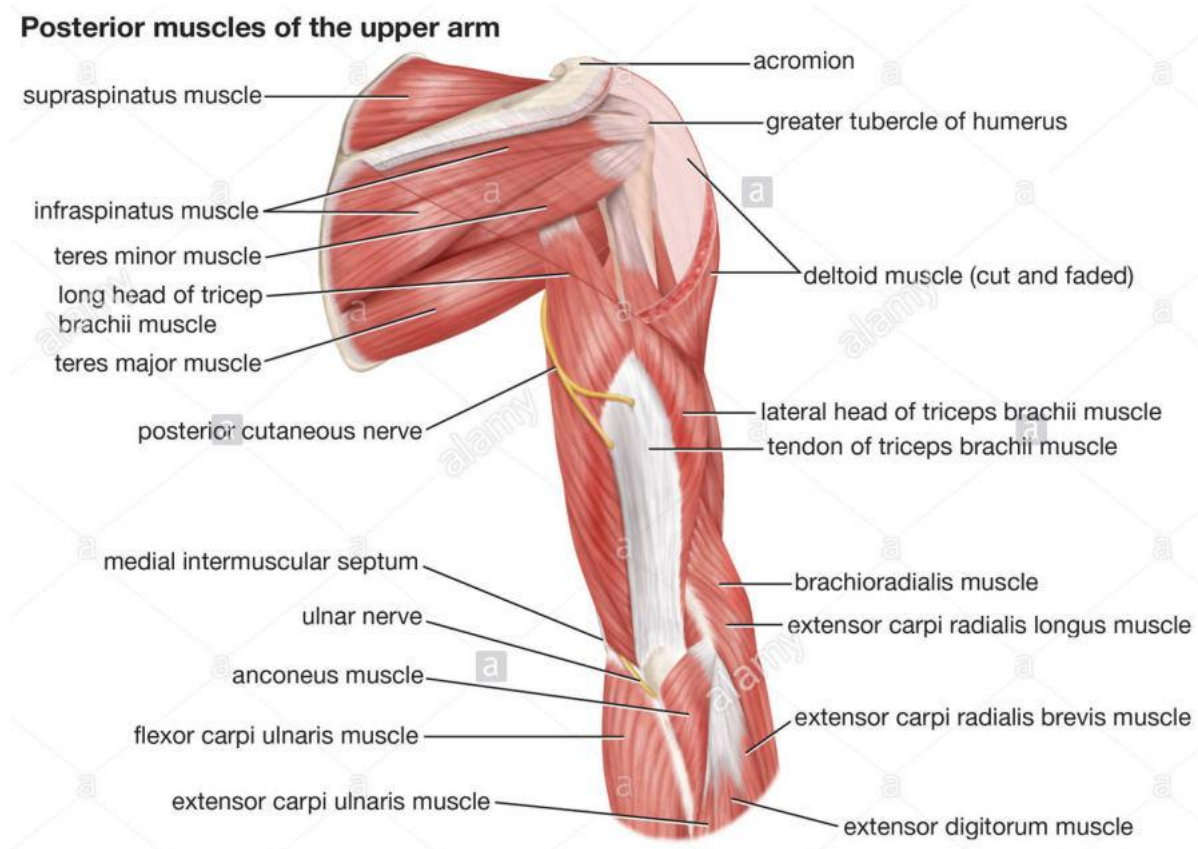

Muscles of Forearm



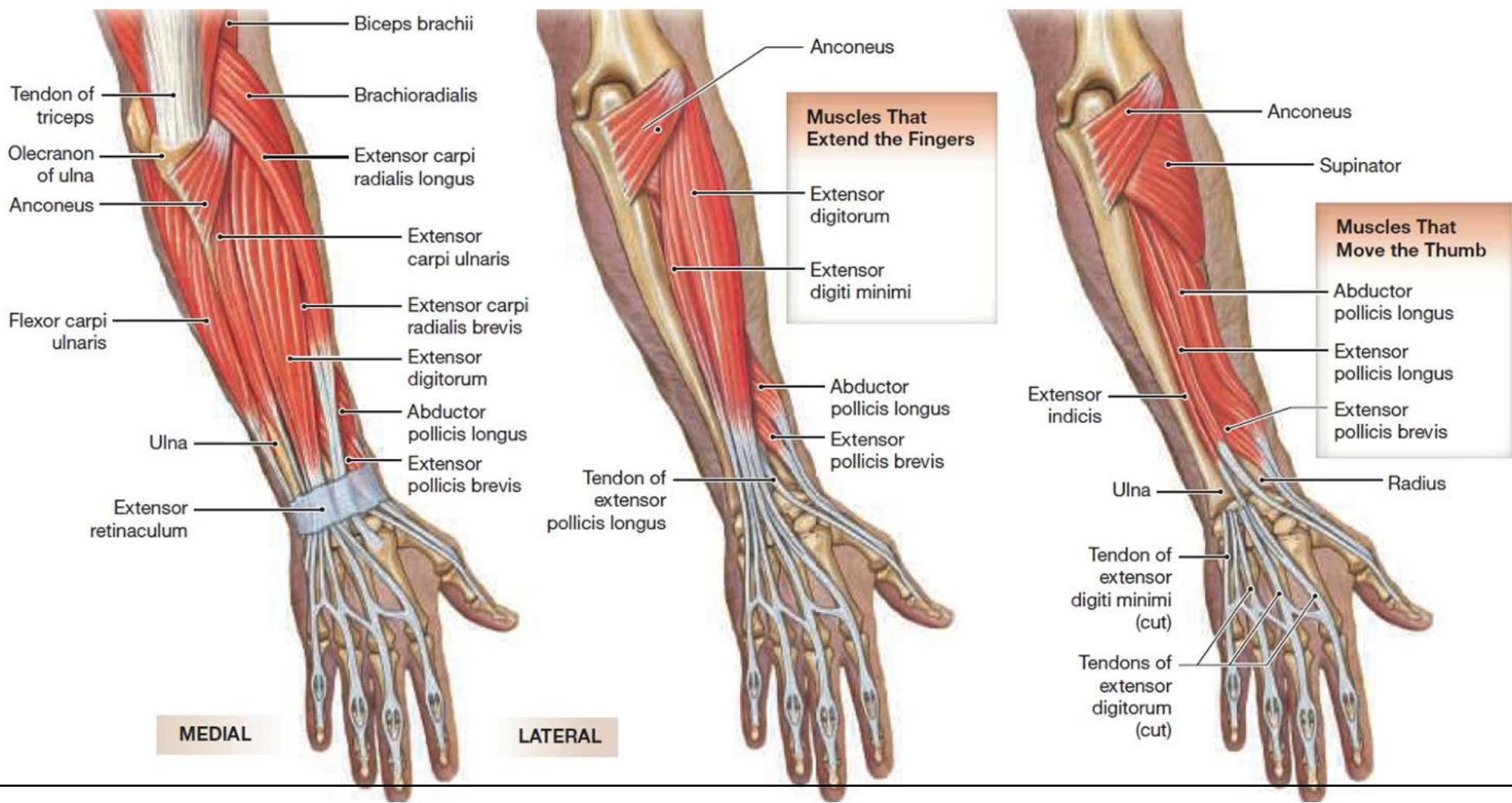

Muscles of Hand



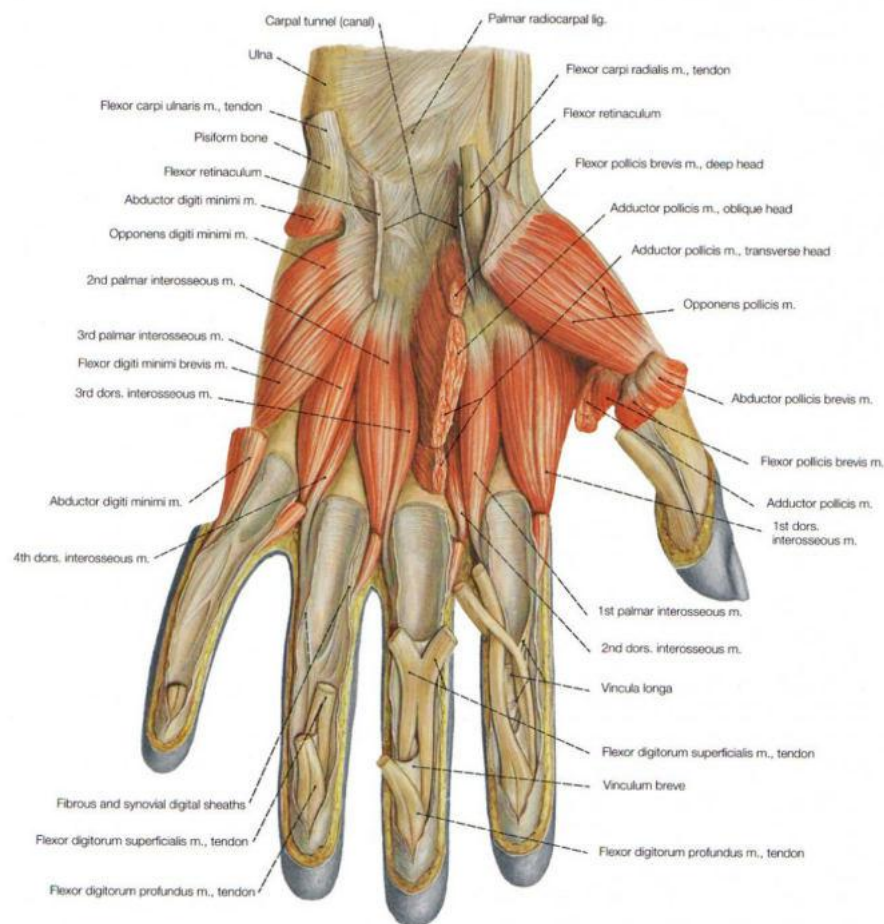

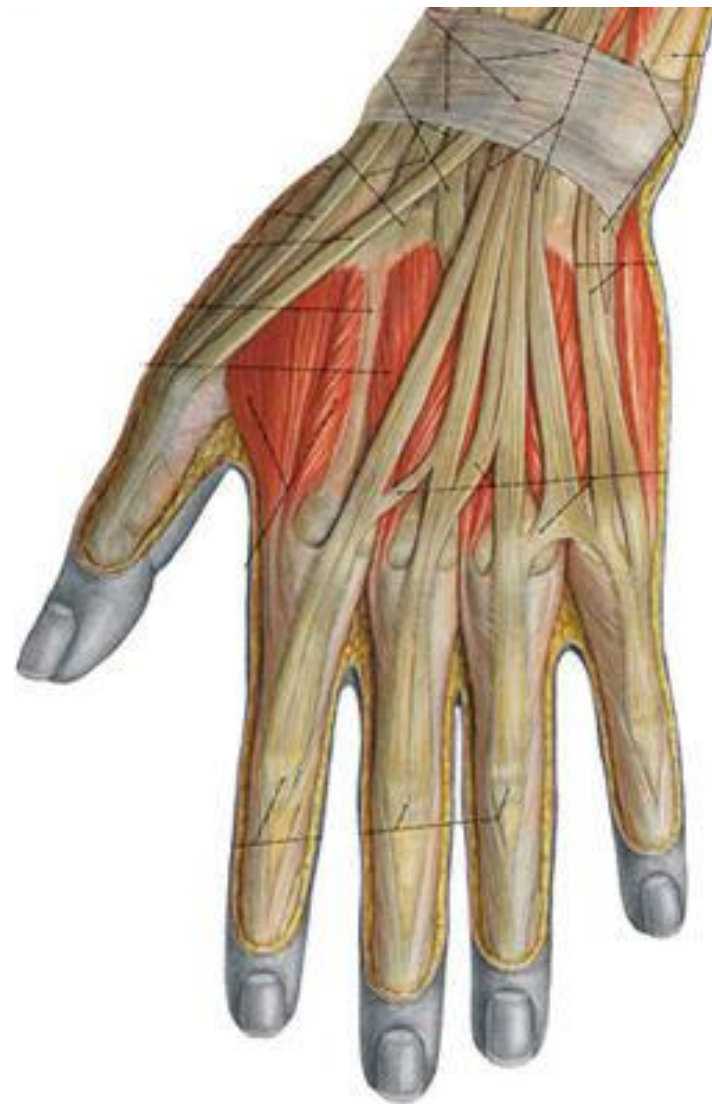

Action Lumbricals and Hand Grip



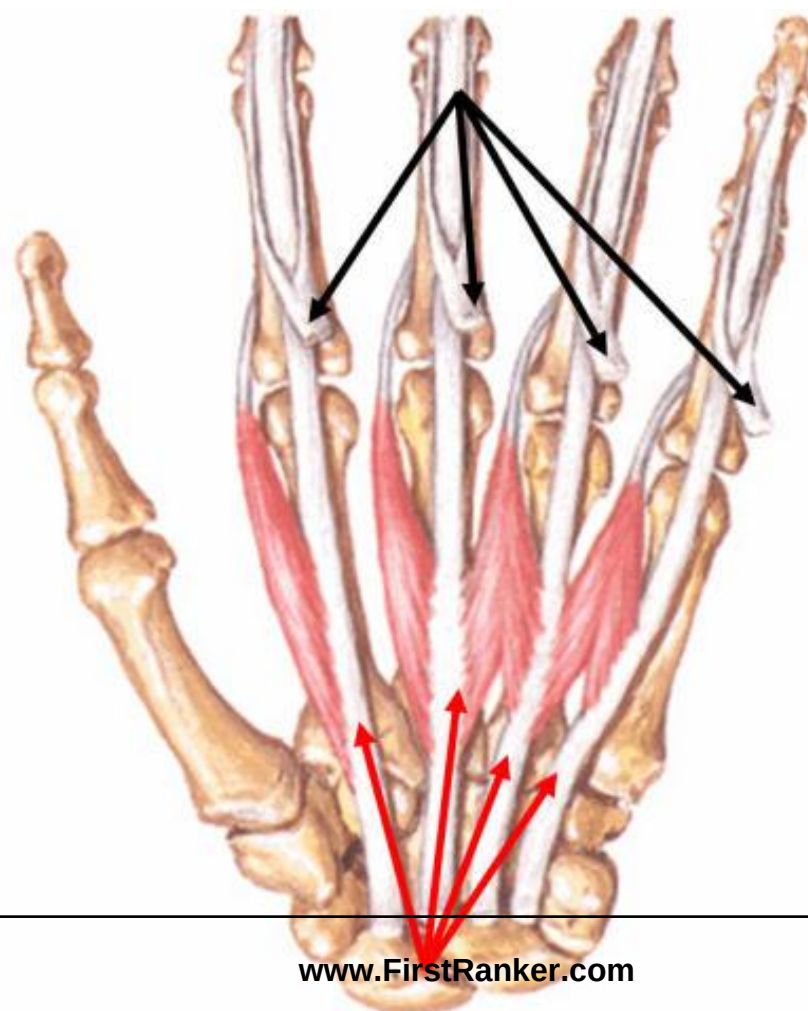

Innervation/Nerve Supply



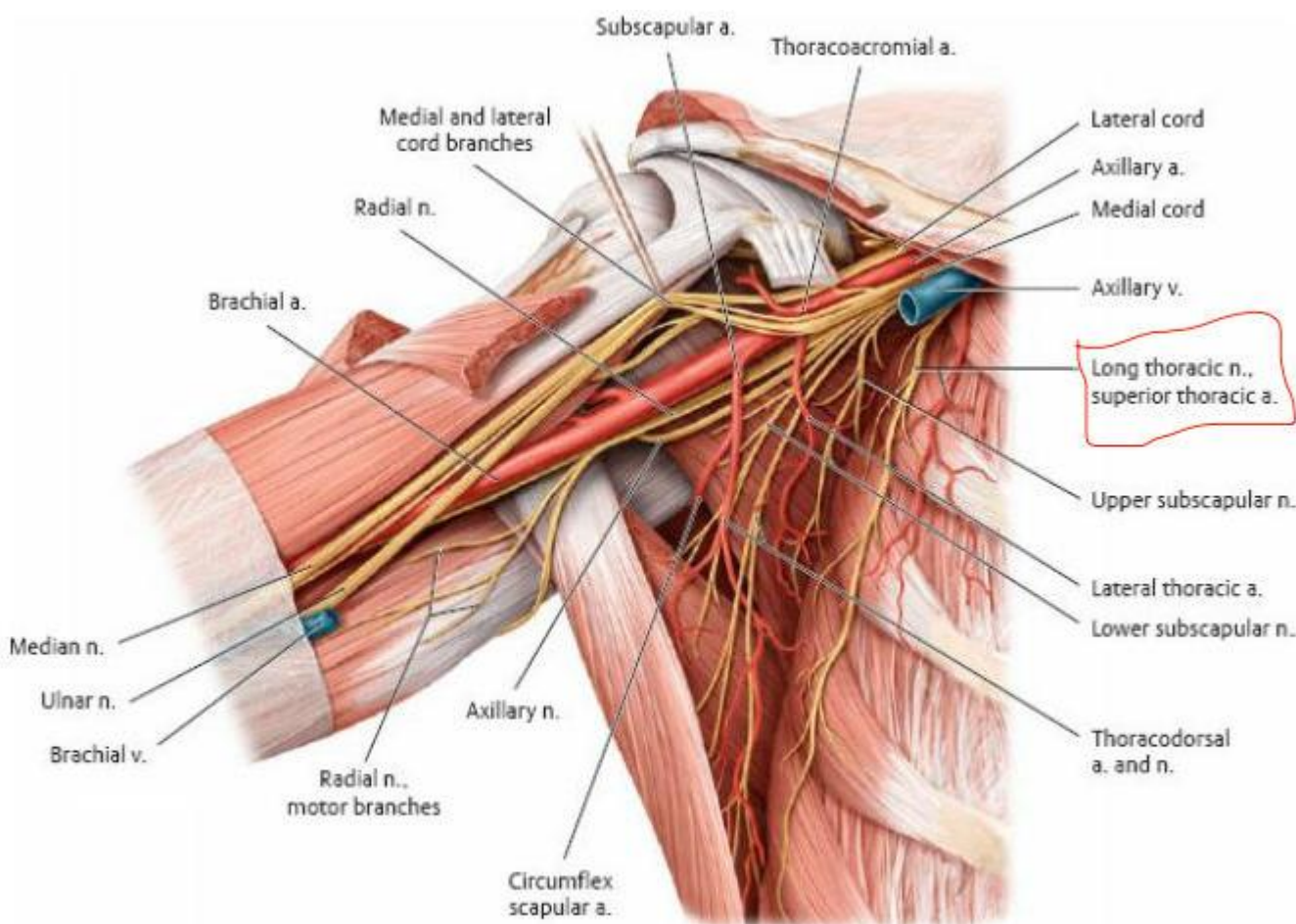

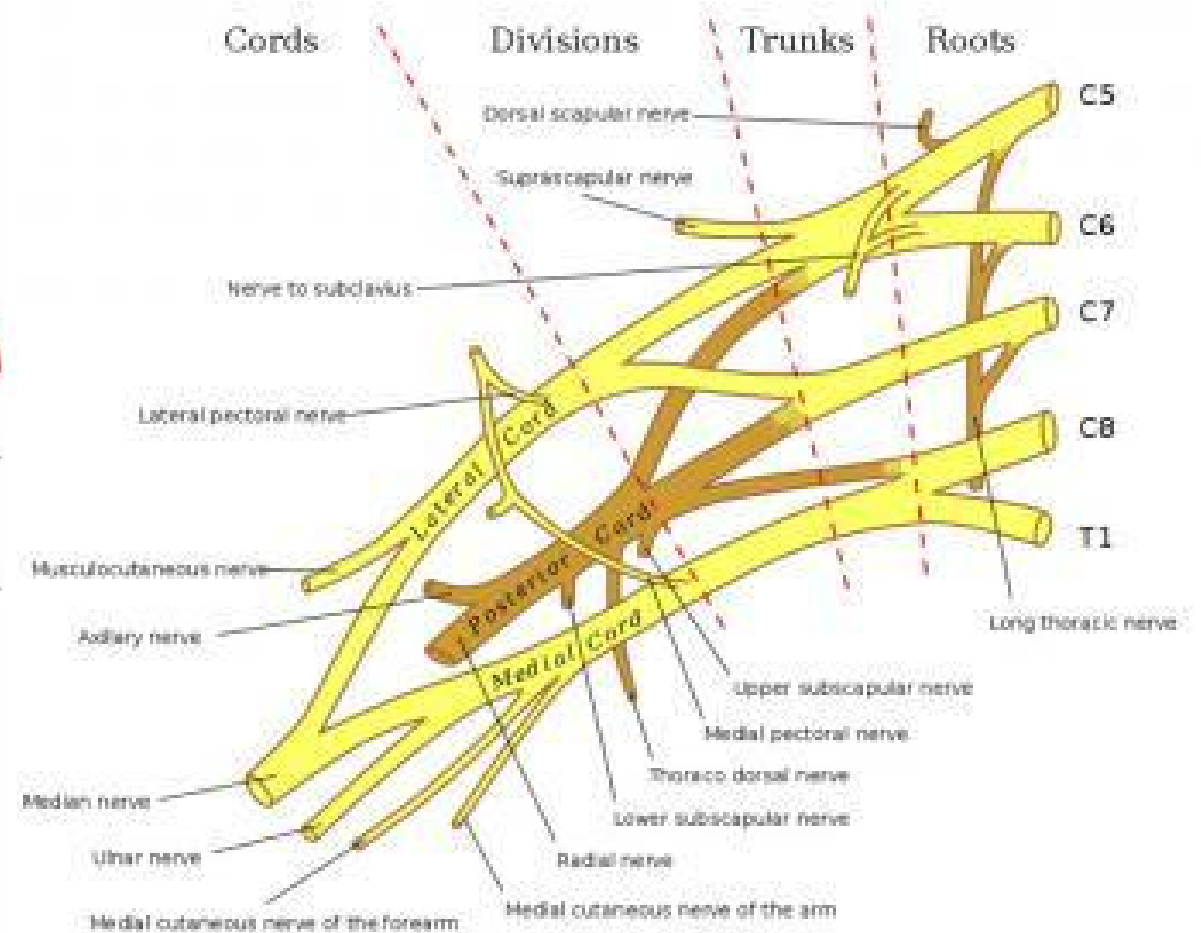

MCQs

Question - All extensor muscles of fore arm are supplied by

- Radial Nerve
- Ulnar Nerve
- Median Nerve
- Axillary Nerve