www.FirstRanker.com www.FirstRanker.com

UPPER LIMB

CADAVERIC DISSECTION IMAGES

firstranker.com



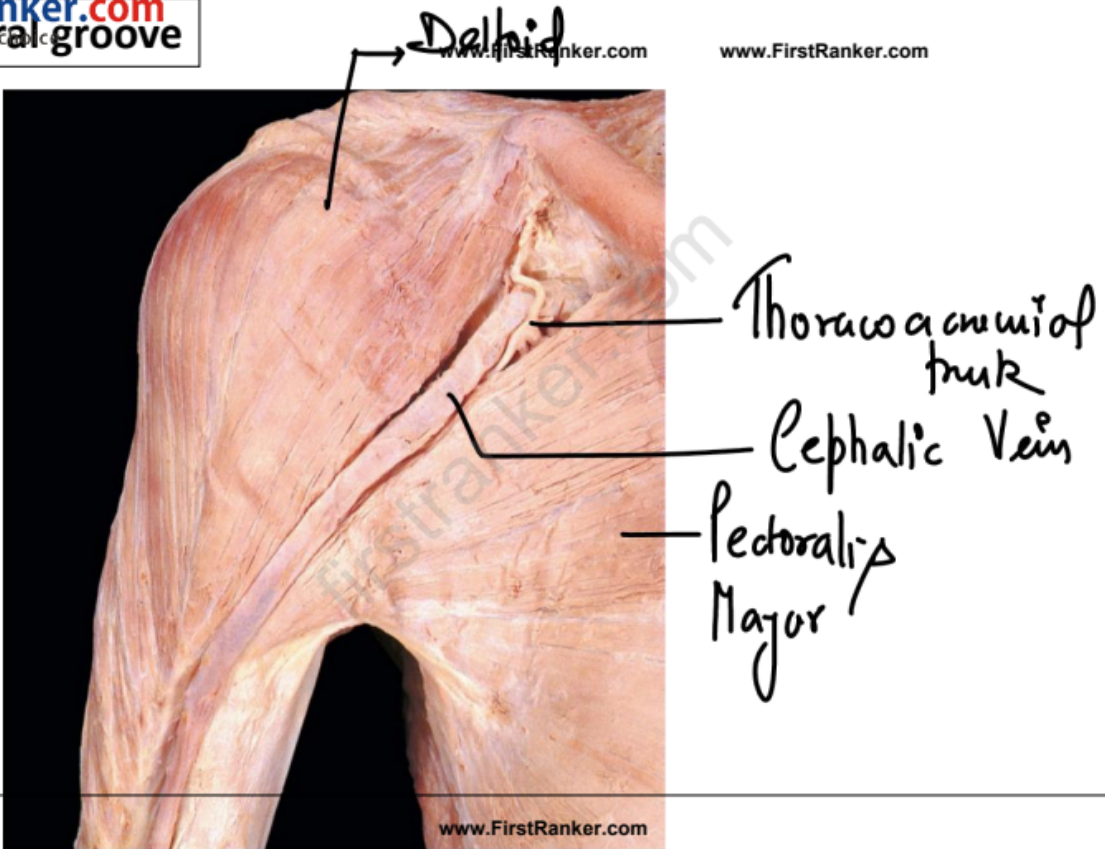

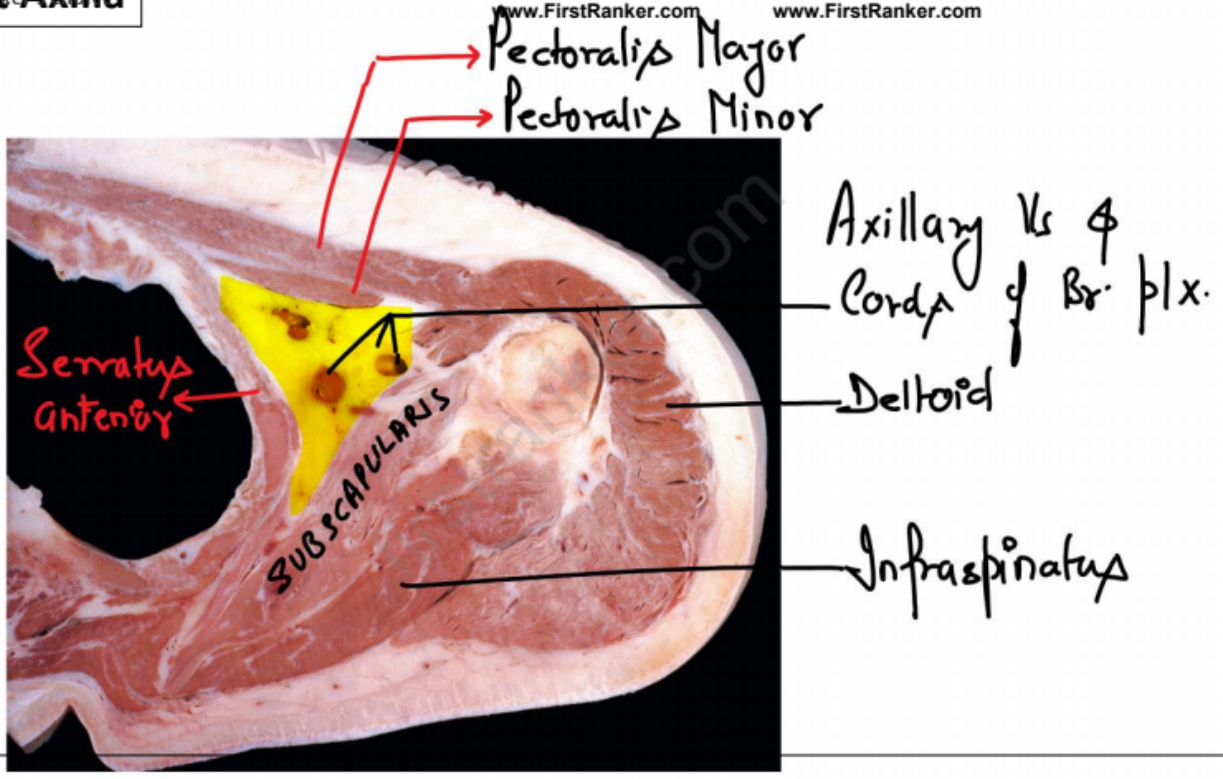

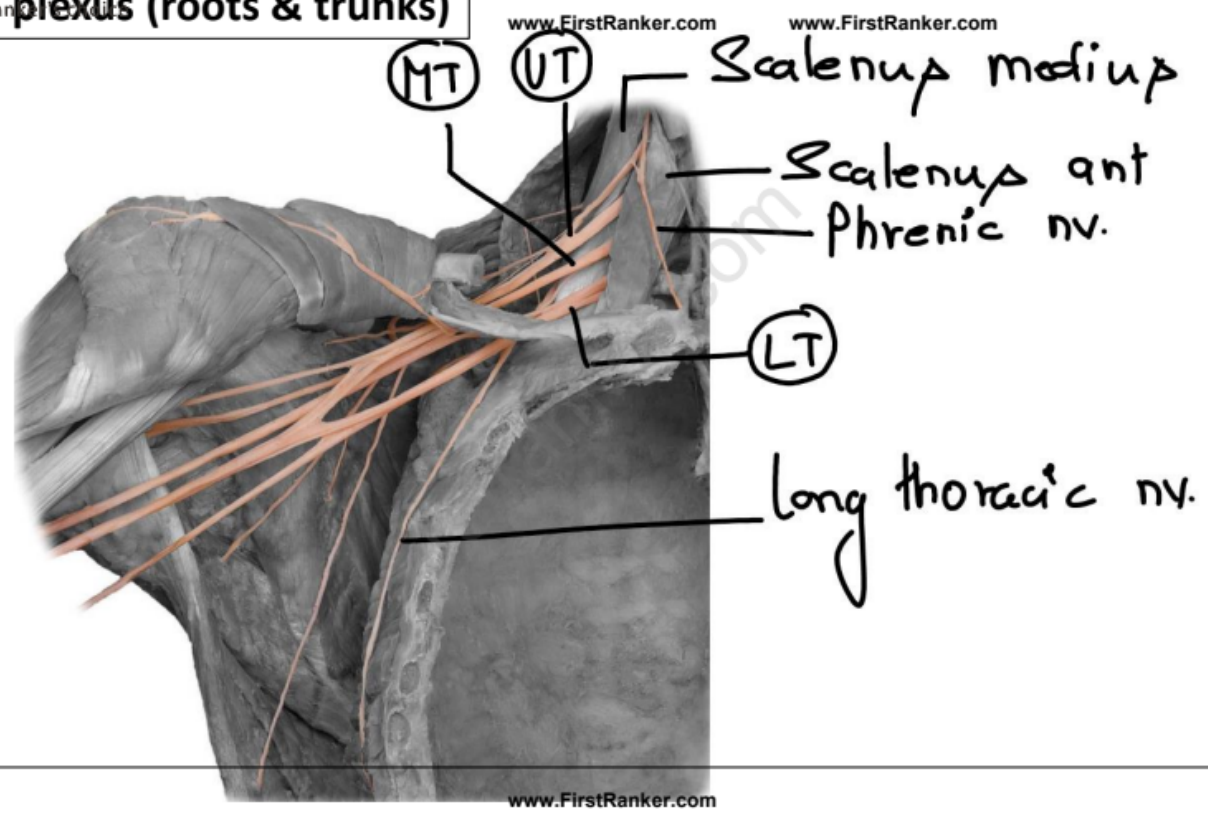

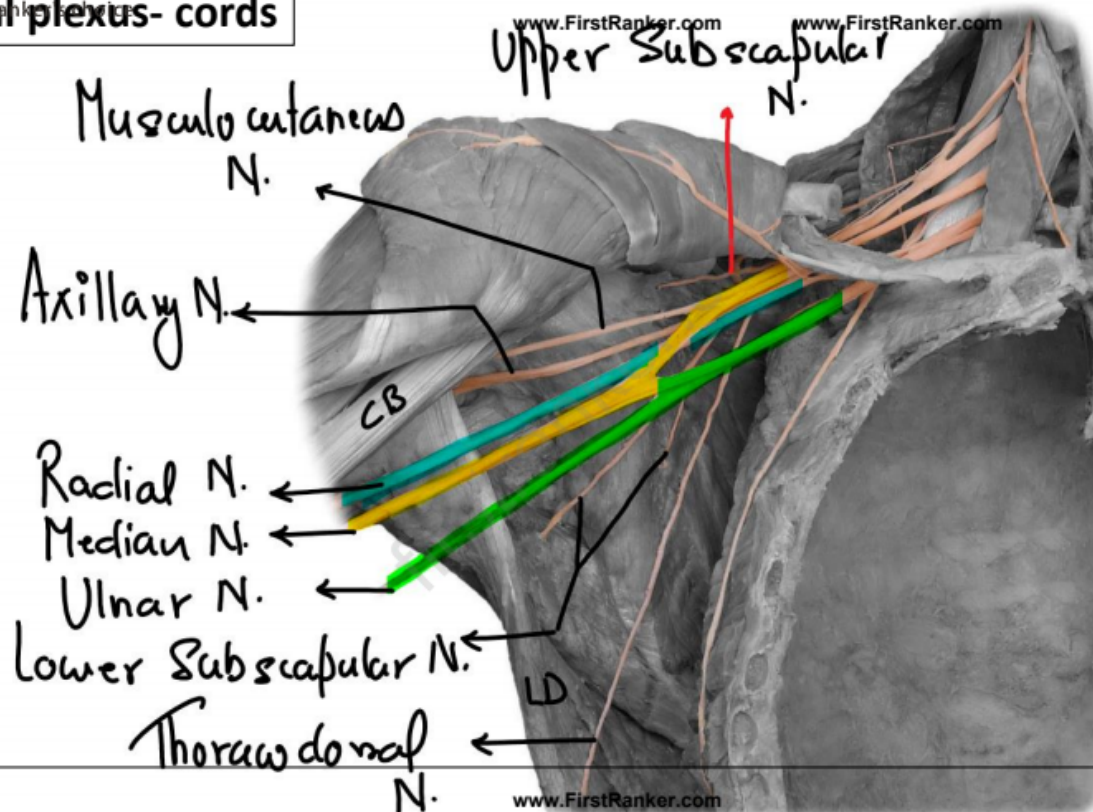

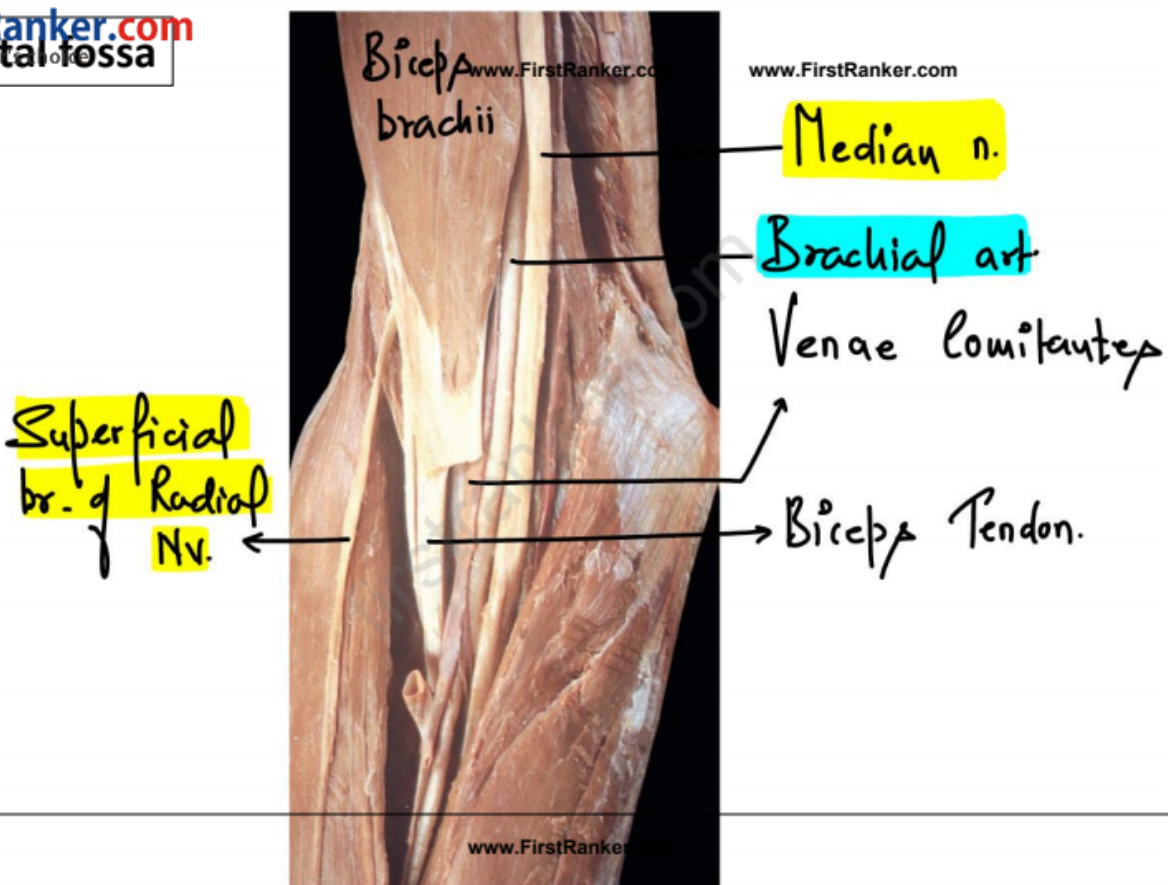

FirstRanker.com
Forearm (anterior view)
Superficial muscles

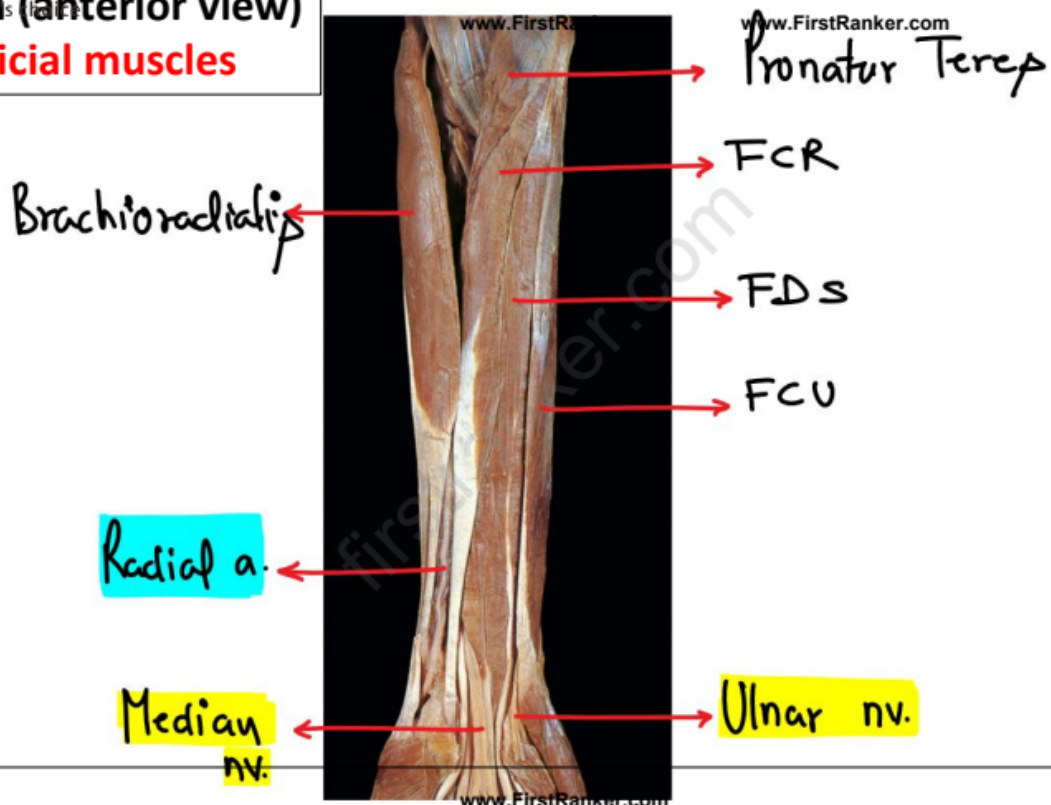

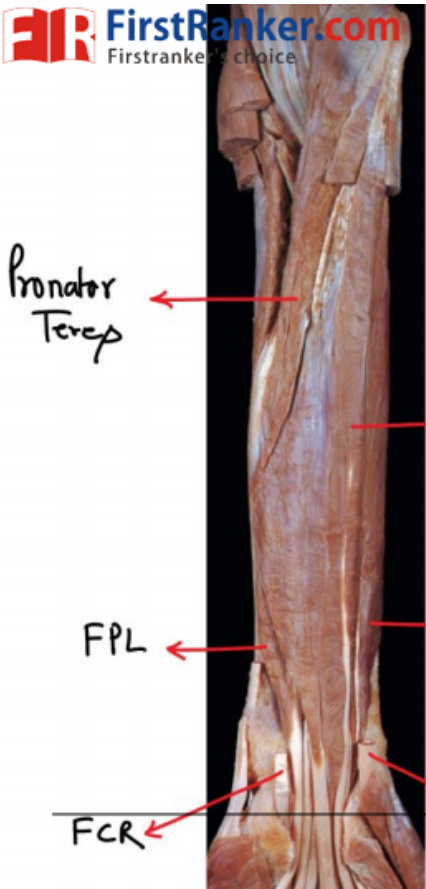

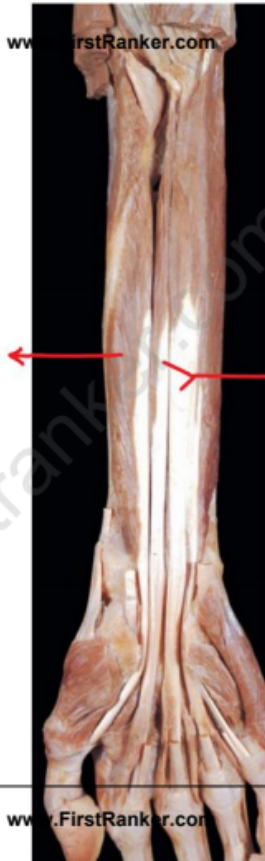

Rt forearm (anterior view)
Deep muscles



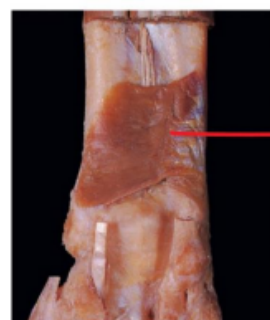

FirstRanker.com
Wrist and palm
(superficial)



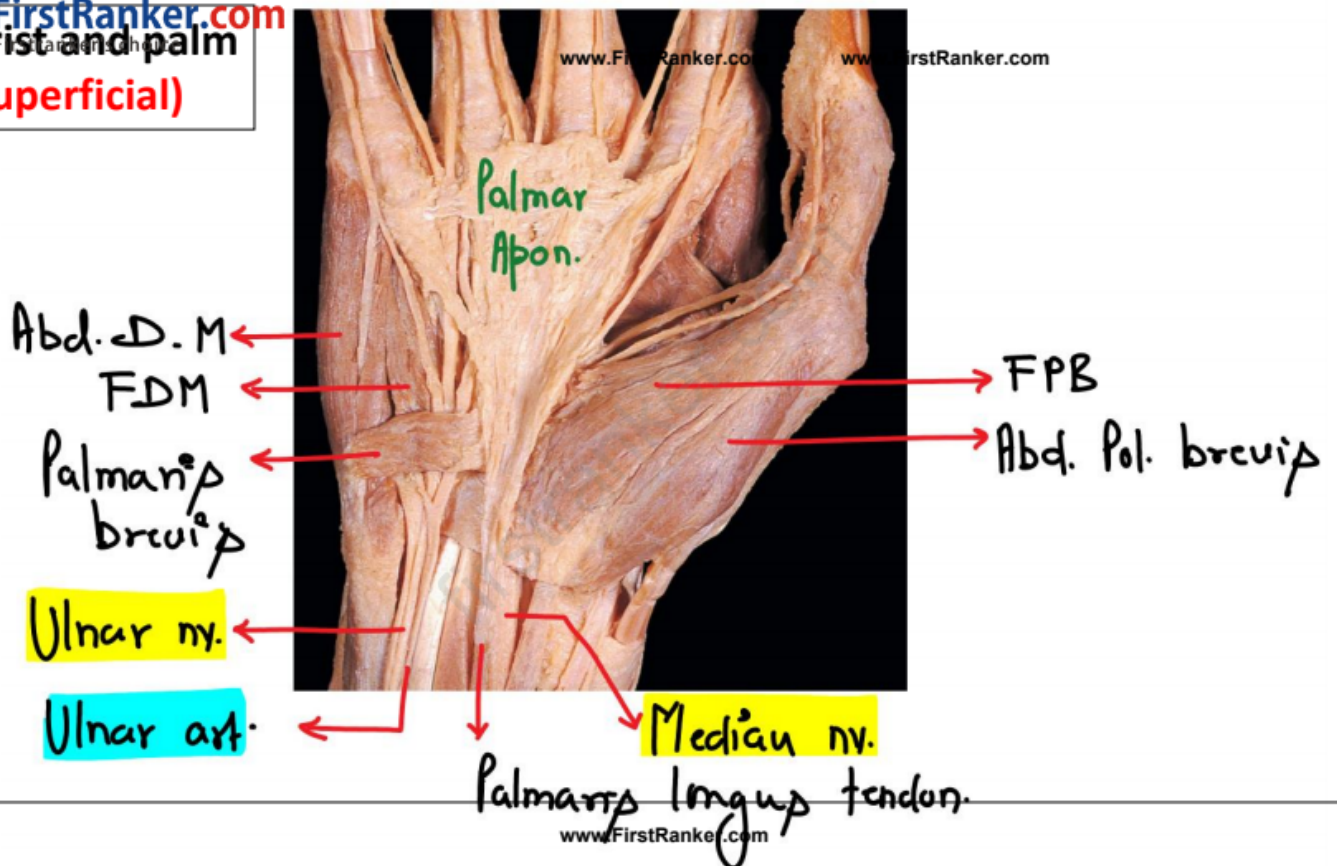

FDS
Tendon.



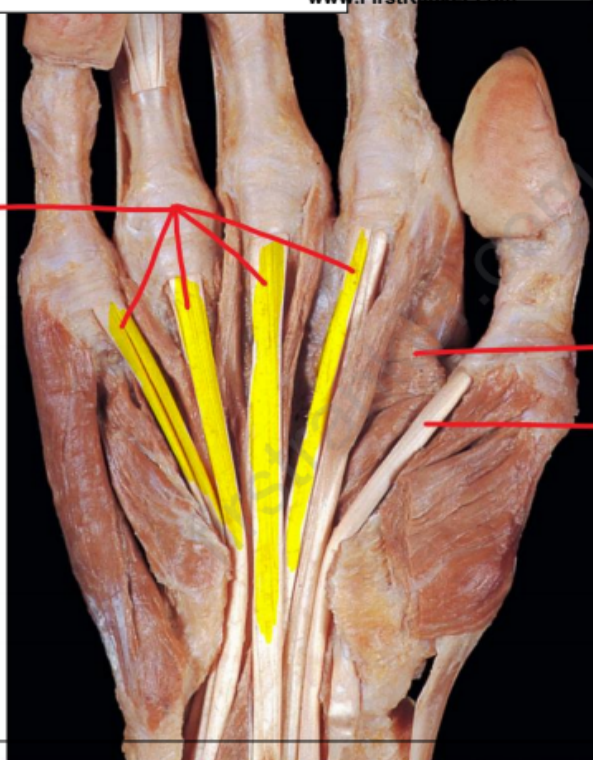

Adductor Pollicis
FPL Tendon



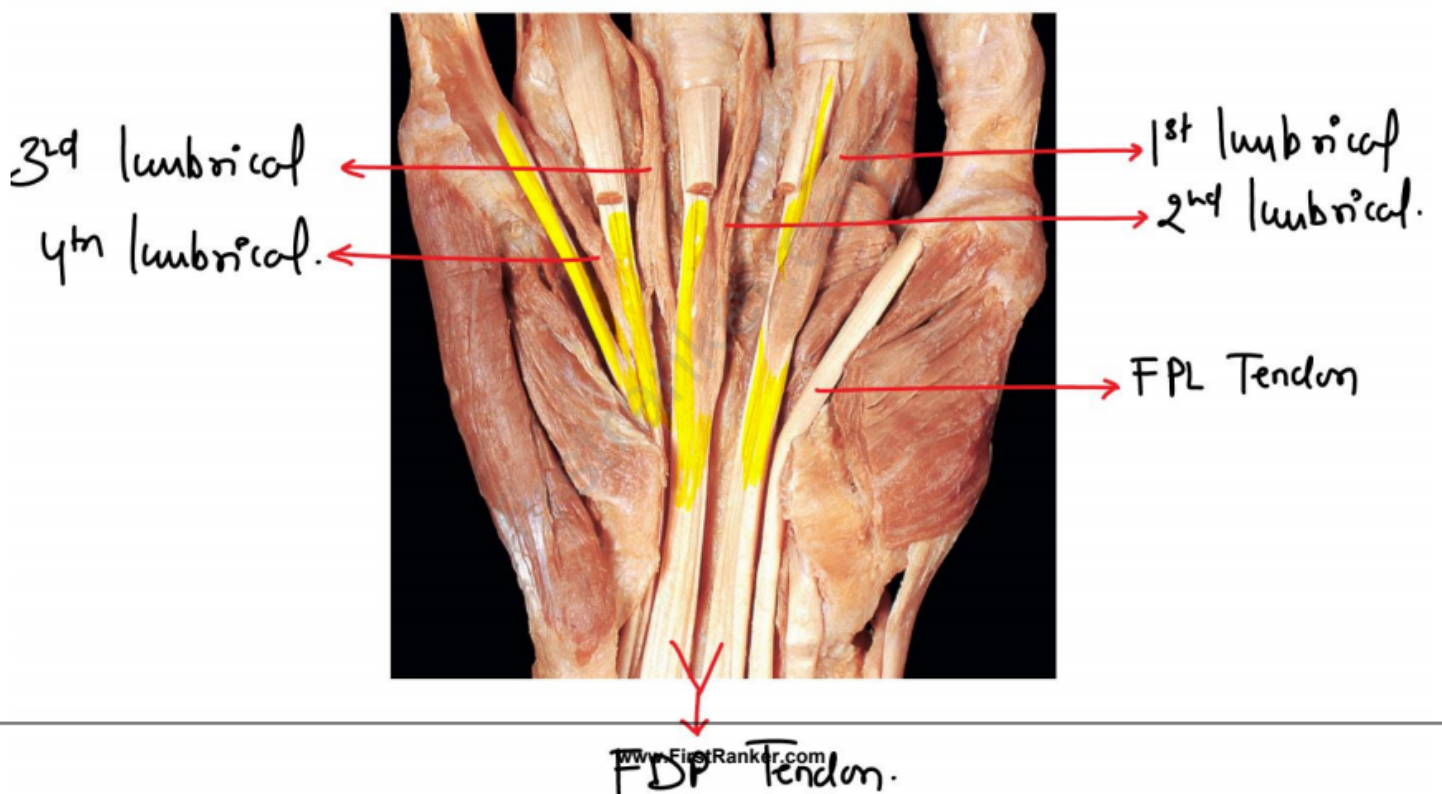

Palmar Interossei (3-4)



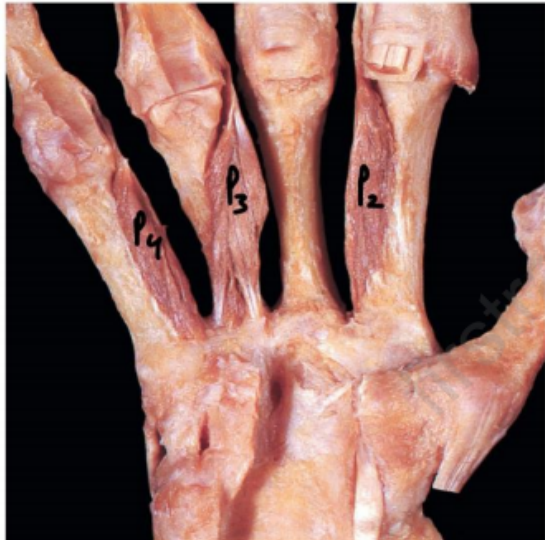

Dorsal Interossei (4)



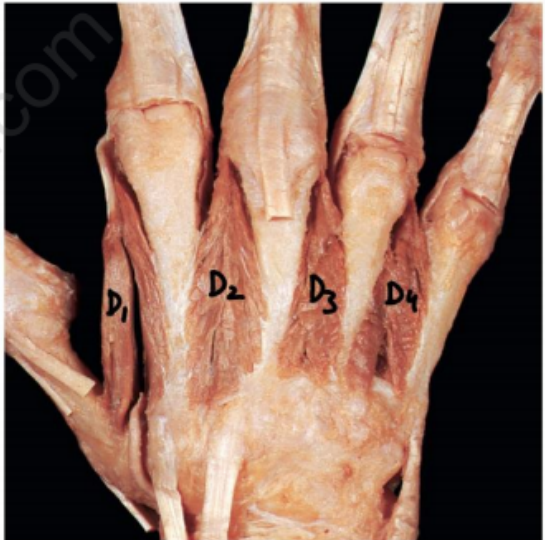

Superficial
Palmar arch.

Ulnar Nv.

Ulnar art.

Recurrent
br of Median
Nv.

Median Nv.

Radial art.

FDS

FCR Tendon.

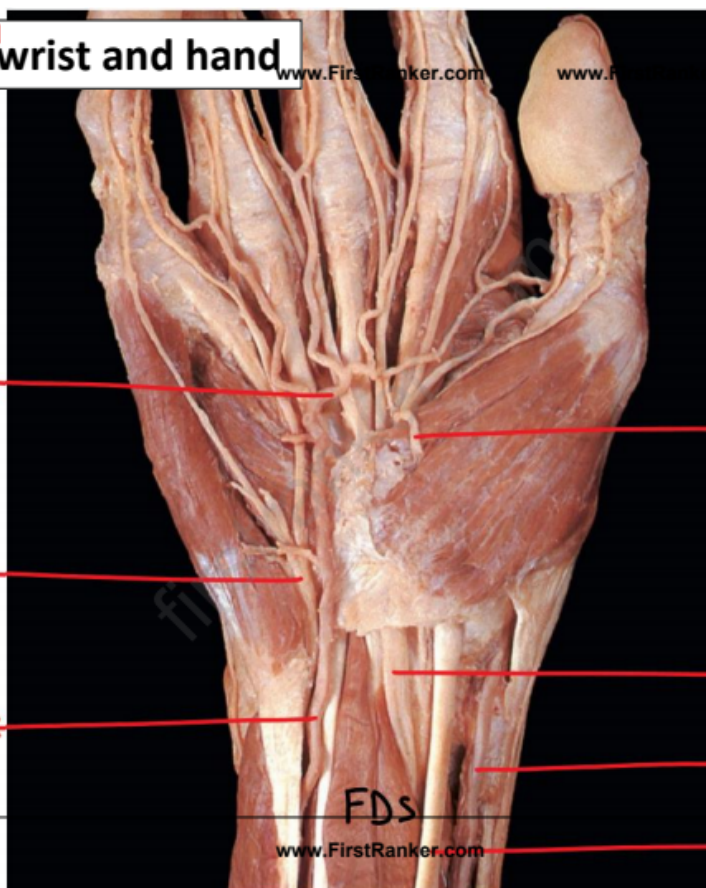

Deep br.
of Ulnar nv.

Ulnar
nv.

Deep
palmar
arch

Radial
artery



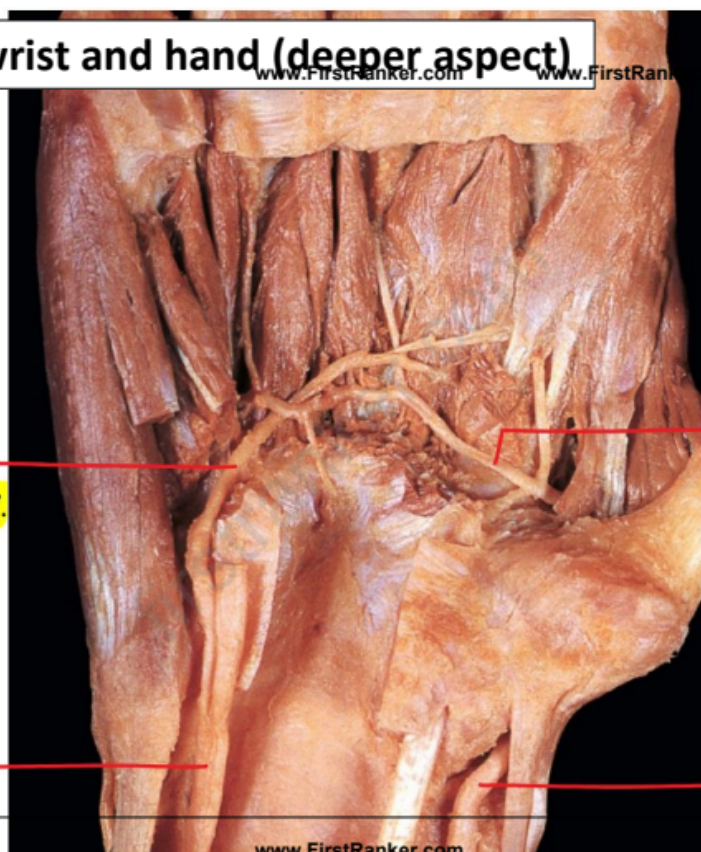

Back of rt forearm (superficial muscles)



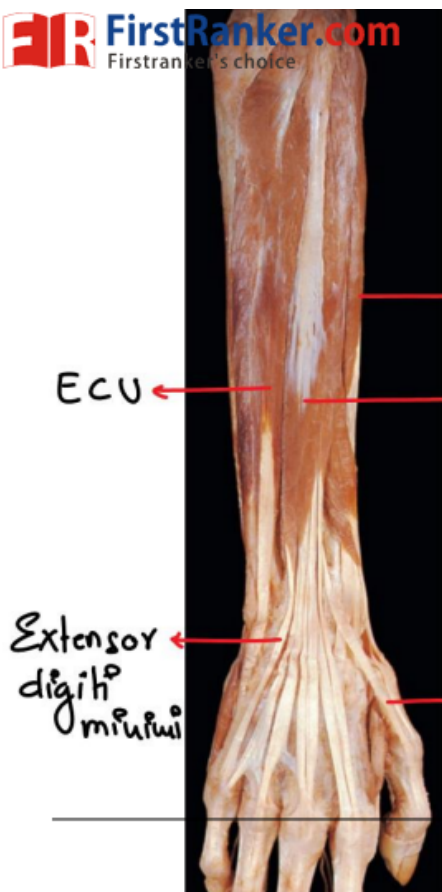

Extensor
Indicis



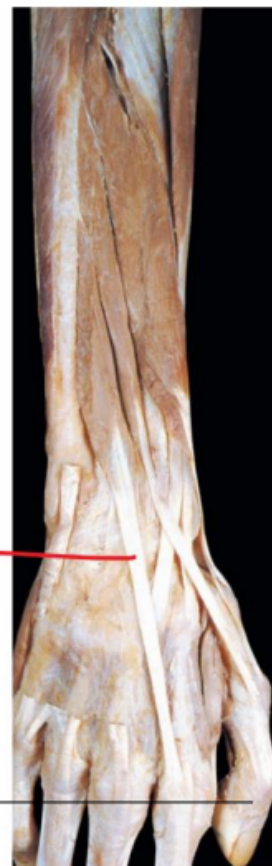

Deep muscles of rt forearm & snuff box

