DERMATOLOGY, VENEREOLOGY & LEPROSY PAPER-I

Time: 3 hours DVD/J/19/06/I

Max. Marks:100

Important instructions:

- Attempt all questions in order.
- Each question carries 10 marks.
- Read the question carefully and answer to the point neatly and legibly.
- Do not leave any blank pages between two answers.
- Indicate the question number correctly for the answer in the margin space.
- Answer all the parts of a single question together.
- Start the answer to a question on a fresh page or leave adequate space between two answers.
- Draw table/diagrams/flowcharts wherever appropriate.

Write short notes on:

1.	a) Transepidermal water loss (TEWL).b) Sebum secretion.	5+5
2.	a) Enumerate special stains used in dermatopathology and describe their appearance.b) Role of cytodiagnosis in infective conditions in dermatology.	5+5
3.	a) Structure of hair with diagram.b) Investigations and treatment of diffuse hair loss in female.	5+5
4.	a) Hemi desmosomes.b) Langerhans cells.c) Mast cell mediators.d) Etiopathogenesis and management of anaphylaxis.	2+2+2+4
5.	a) Focal dyskeratosis.b) Micro-abscesses in relation to histopathology.	3+7
6.	a) Histopathology of Tophy. b) Histopathology of Granuloma annulare.	6+4
7.	a) Technique of skin biopsy.b) Transport medium for skin biopsy.	5+5

P.T.O.

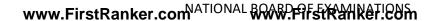



DERMATOLOGY, VENEREOLOGY & LEPROSY PAPER-I

8. a) Types of scale and their presentations in various 5+(2+3) dermatosis.

- b) A nine-year-old baby presented with itchy scaly patch on the scalp. Discuss:
 - i. Differential diagnosis
 - ii. Management
- 9. a) Pharmacological management of generalized pruritus.

6+4

- b) Causes of generalized pruritus.
- 10. a) Enumerate keratotic follicular disorders.

3+(4+3)

b) Clinical features and histopathological findings in Darier's disease.

MWW.FirstRanker.com