

DERMATOLOGY, VENEREOLOGY & LEPROSY PAPER-II

Time: 3 hours DVD/J/19/06/II

Max. Marks:100

Important instructions:

- Attempt all questions in order.
- Each question carries 10 marks.
- Read the question carefully and answer to the point neatly and legibly.
- Do not leave any blank pages between two answers.
- Indicate the question number correctly for the answer in the margin space.
- Answer all the parts of a single question together.
- Start the answer to a question on a fresh page or leave adequate space between two answers.
- Draw table/diagrams/flowcharts wherever appropriate.

Write short notes on:

1.	a) Enlist types of ichthyosiform congenital dermatosis.b) Histological features in differentiation of ichthyosiform disorders.c) Harlequin ichthyosis.	3+3+4
2.	Mycetoma: a) Etiology. b) Clinical features. c) Investigations and management.	2+4+4
3.	Describe nail changes and their pathogenesis in: a) Lichen planus.b) Psoriasis.	5+5
4.	a) Drug induced Lichenoid eruptions.b) Drug induced Acneiform eruptions.	5+5
5.	a) Solar spectrum in chronic actinic damage on skin.b) Clinical features and complications of chronic actinic dermatitis.c) Management of chronic actinic dermatitis	3+4+3
6.	Psoriatic arthritis: a) Clinical features. b) Radiological findings. c) Differential diagnosis. d) Management.	3+2+2+3
7.	a) Enlist various severity scores in dermatology.b) Assessment of psychosocial impact in vitiligo.c) Counselling in vitiligo	4+3+3
	o, coancoming in viange	P.T.O.

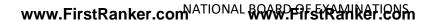



DERMATOLOGY, VENEREOLOGY & LEPROSY PAPER-II

8.	Erythema nodosum:	4+3+3
	· — · ·	

- a) Etiology.
- b) Investigations.
- c) Management.
- 9. a) Dermatoses having dermal deposits. 5+5
 - b) Clinical features of various dermatoses due to transepidermal elimination.
- 10. a) Role of Pityrosporum in dermatology. 3+4+3
 - b) Etiopathogenesis and clinical feature of seborrheic dermatitis.
 - c) Candidial infection as superinfection.

MMM.FitstRanker.com