X-RAYS (RADIOLOGY)

Plane Radiographs

A. UPPER LIMB

SHOULDER: AP VIEW



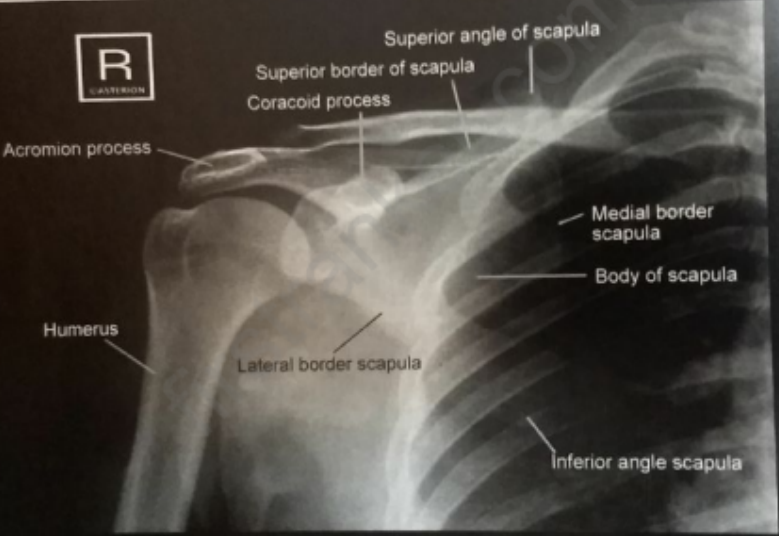

ARM: AP VIEW

ELBOW

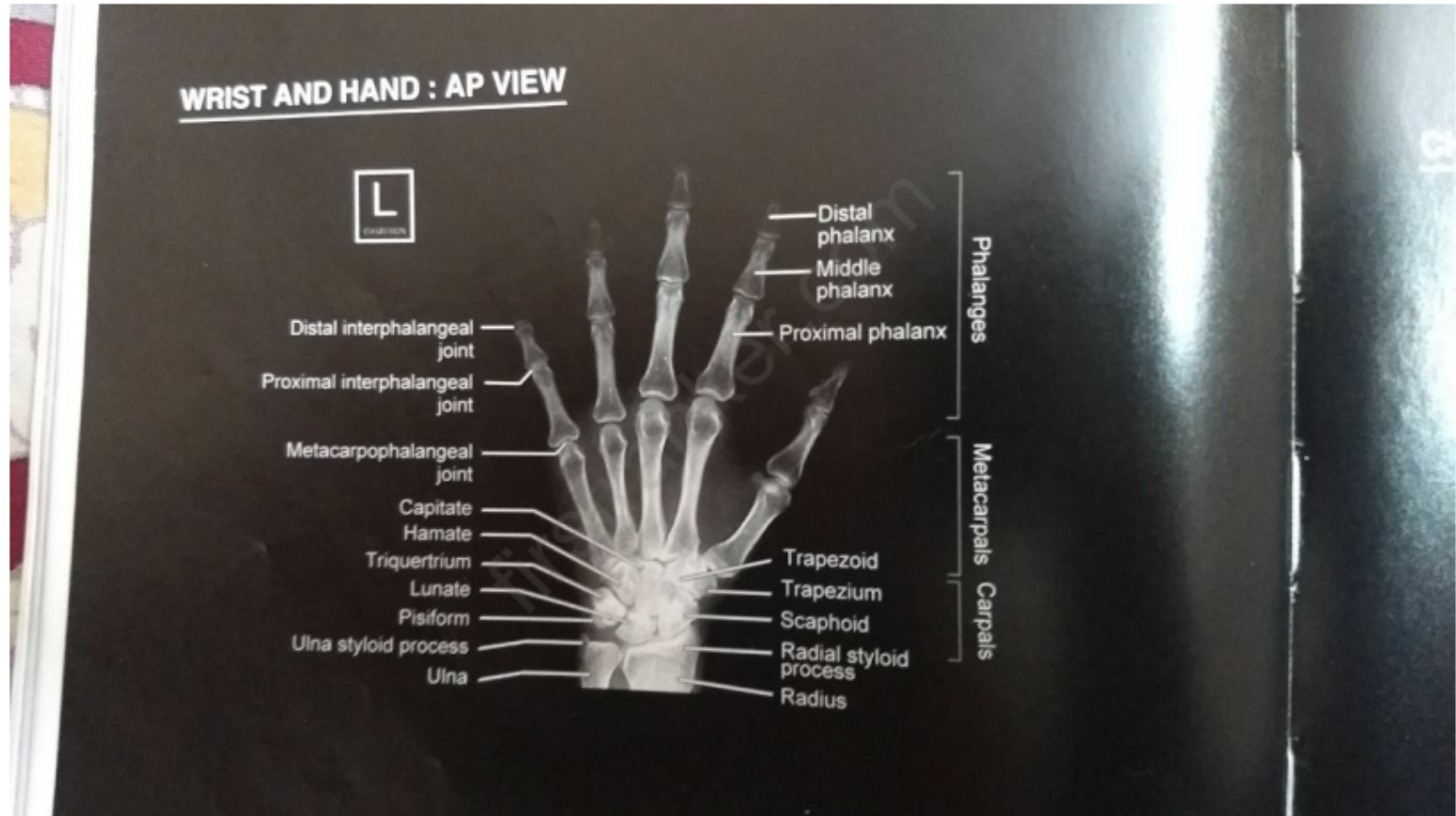

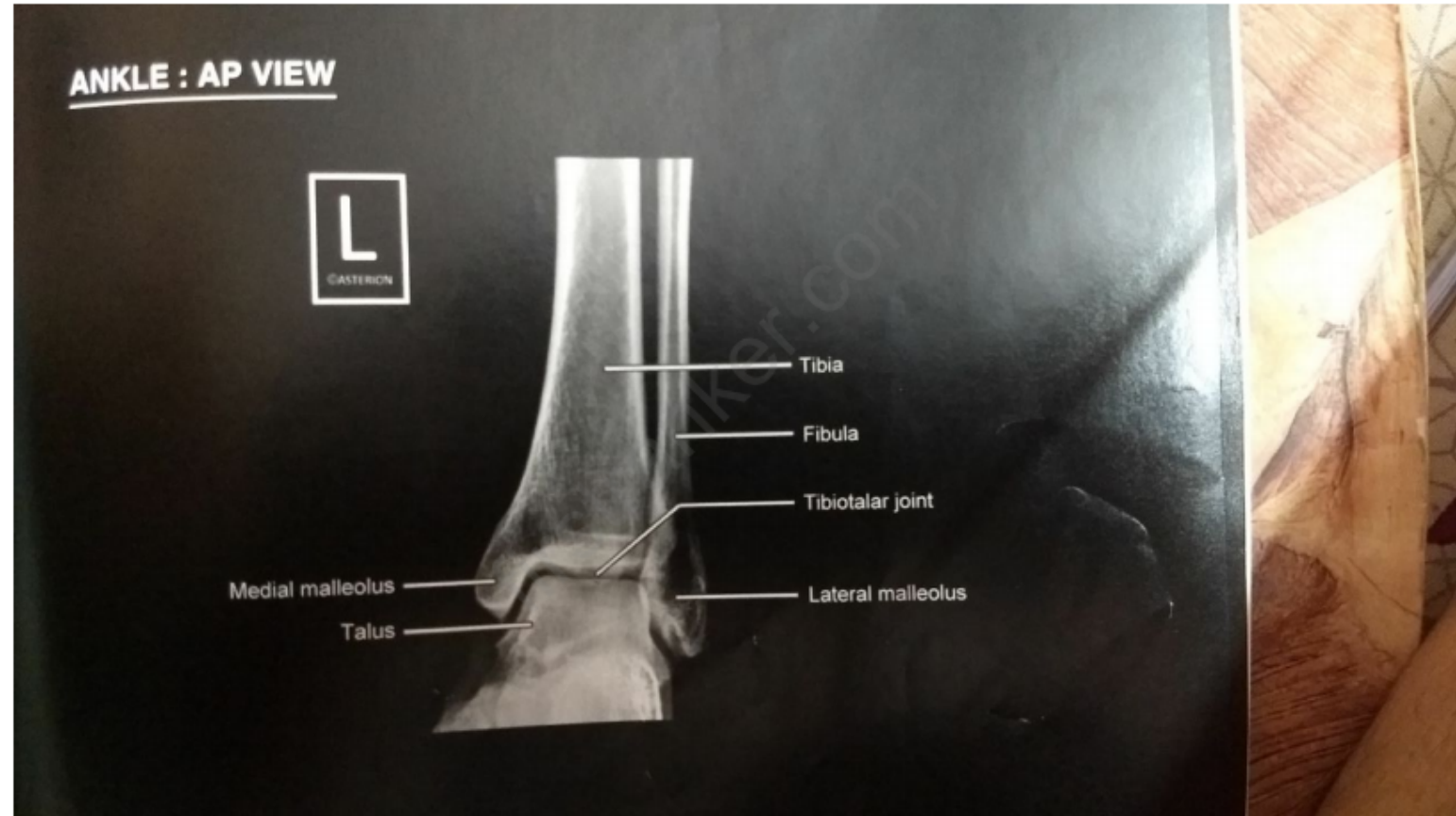

FOREARM : AP VIEW

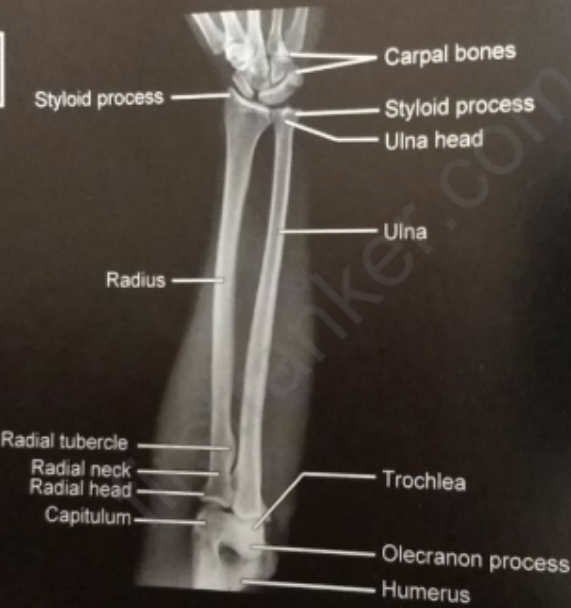

WRIST AND HAND : AP VIEW











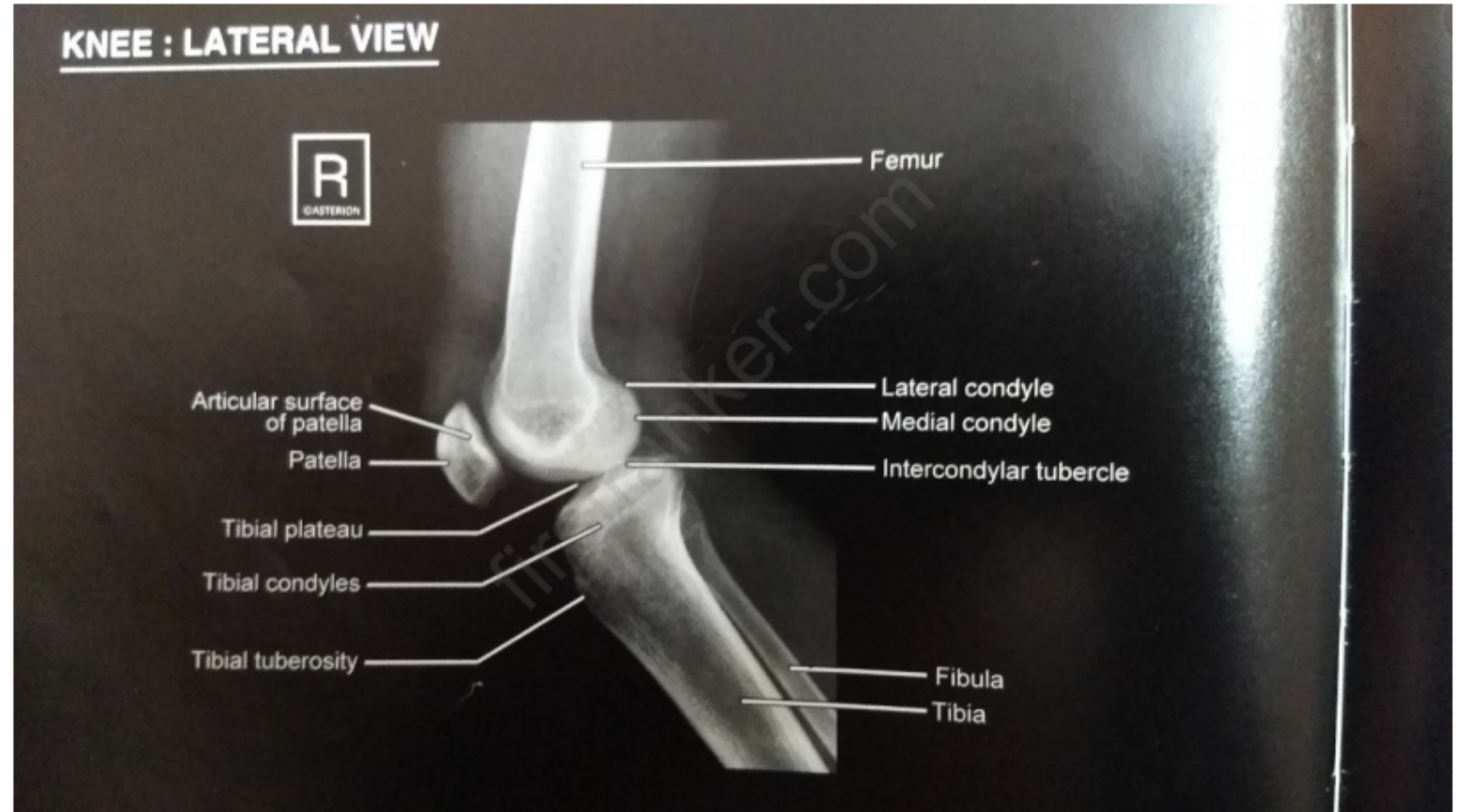

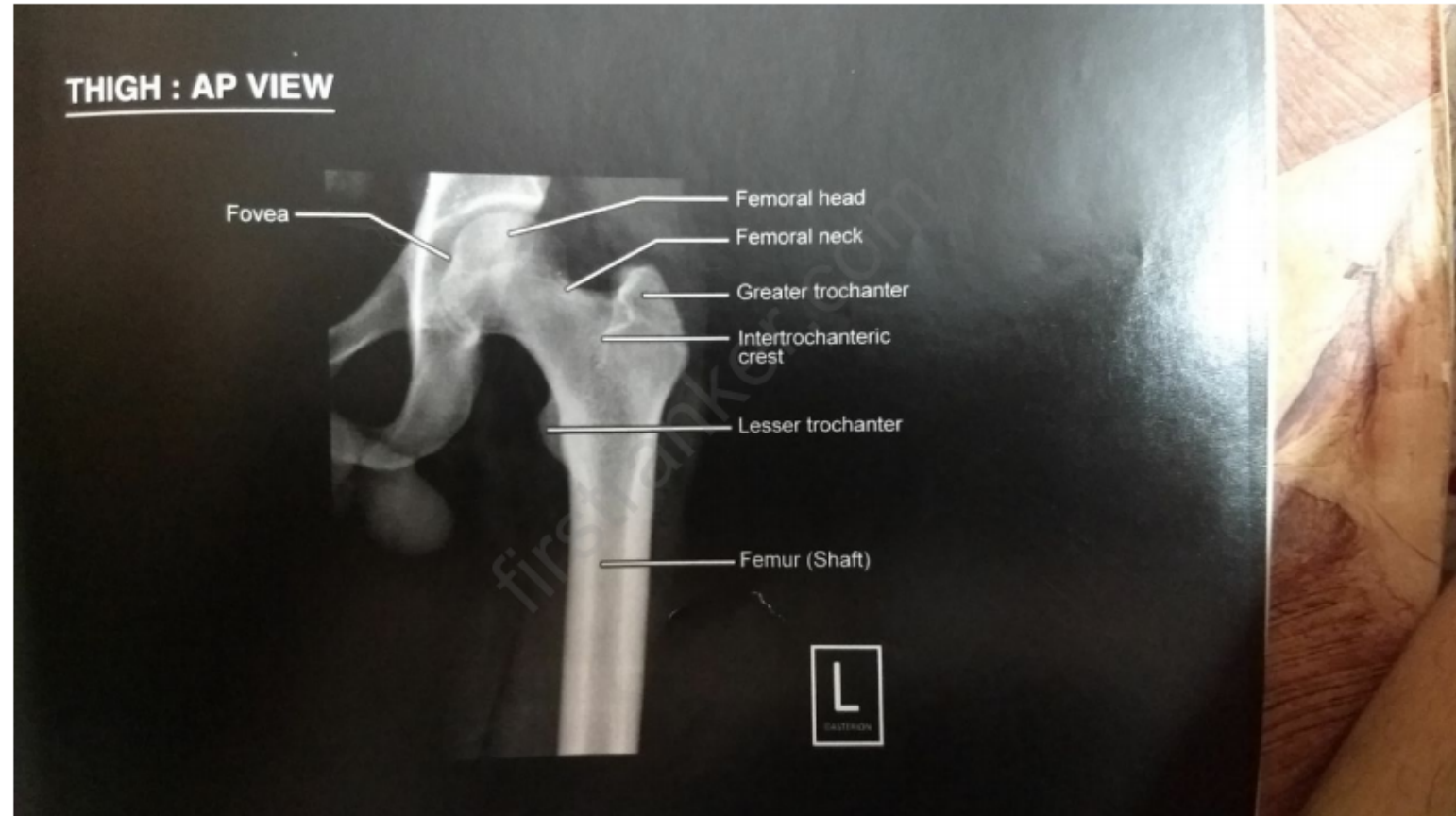

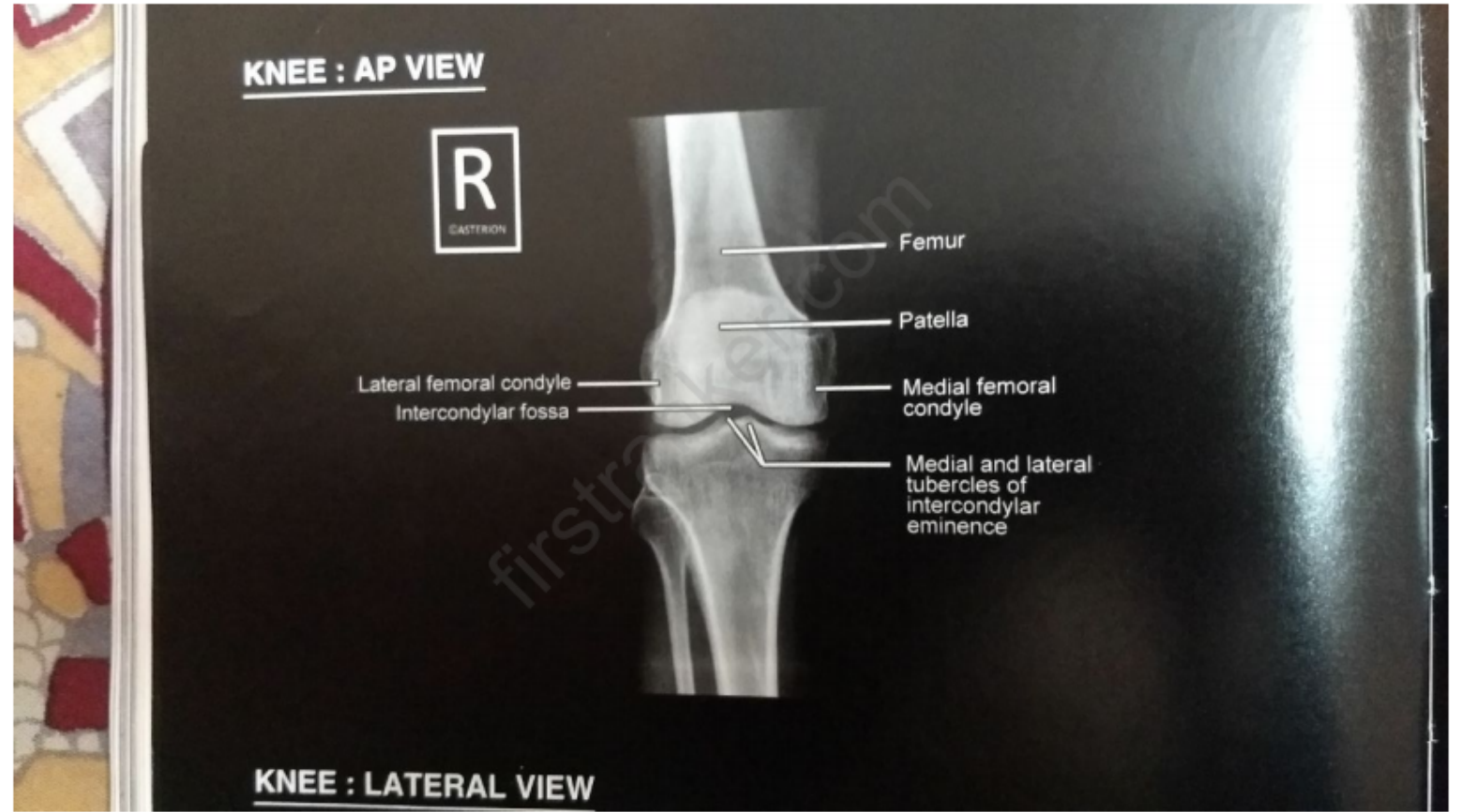

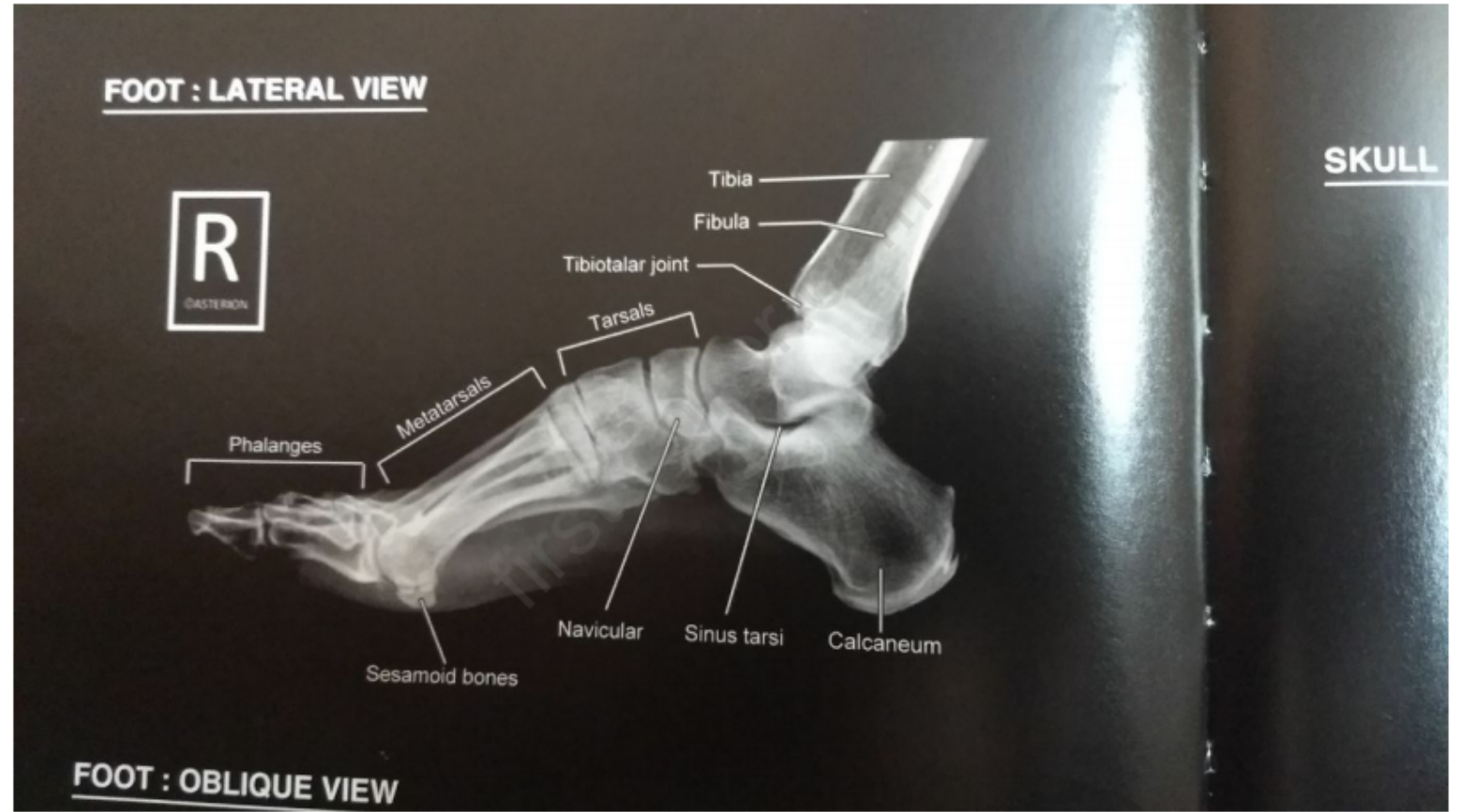

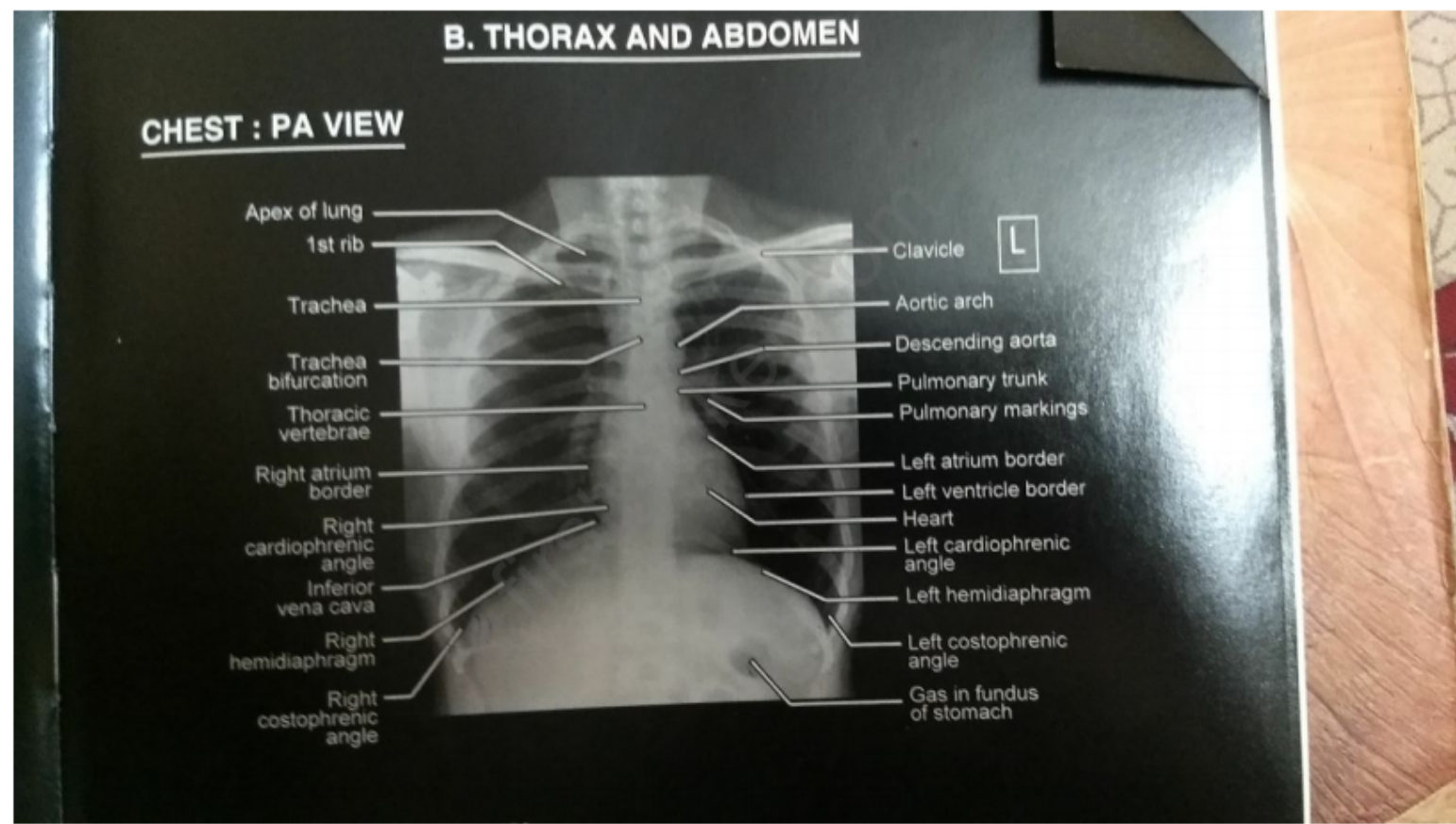

ARM: AP VIEW



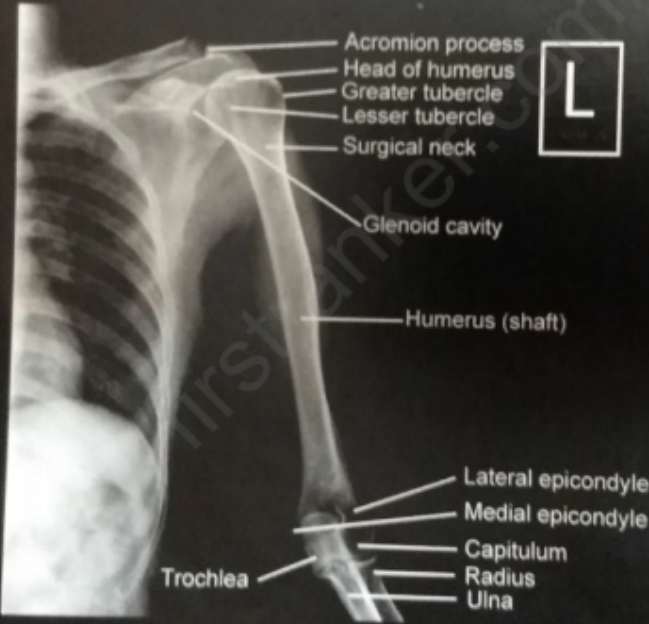

ELBOW: AP VIEW



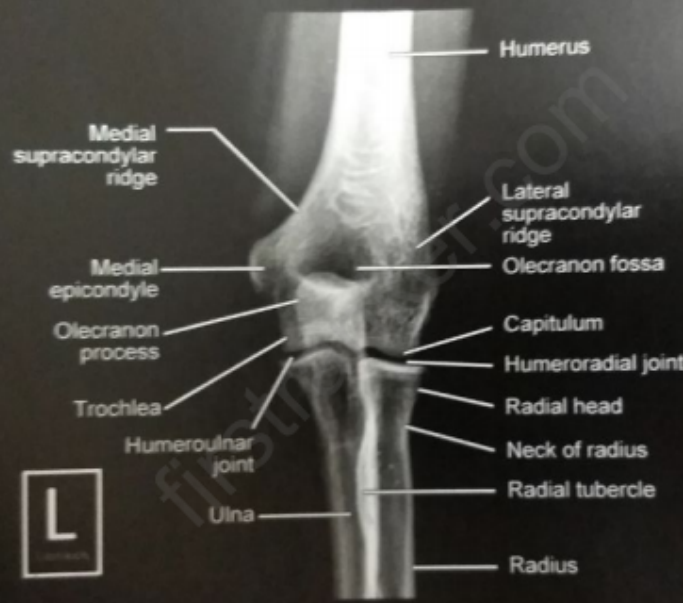

ELBOW: LATERAL VIEW

