1 UNICELLULAR GLAND
Goblet Cell

GLAND



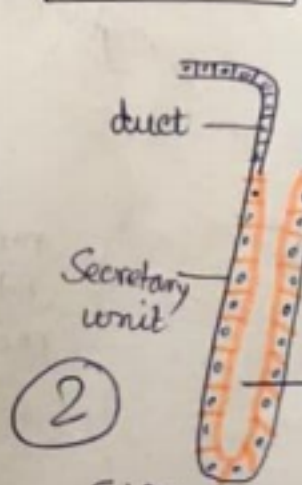

2 SIMPLE TUBULAR



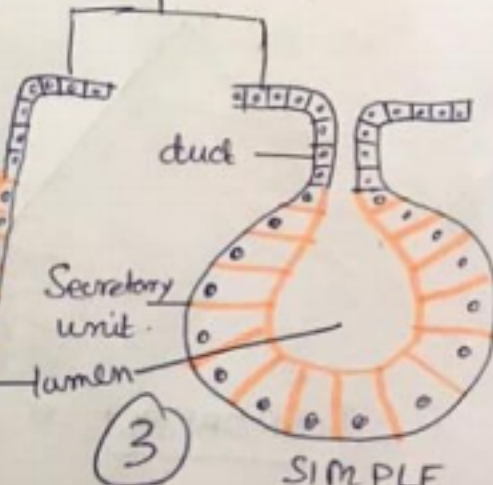

3 SIMPLE ALVEOLAR



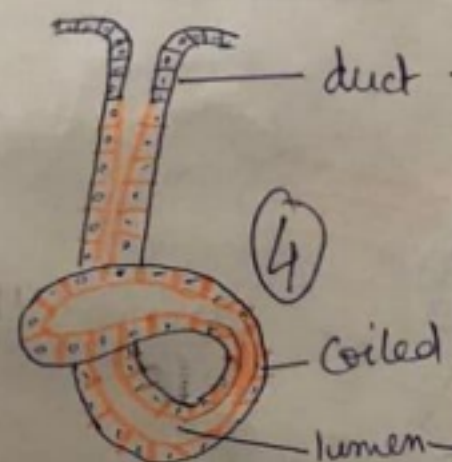

4 SIMPLE COILED TUBULAR



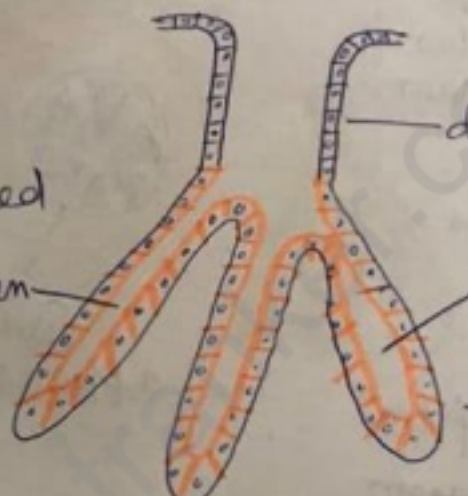

SIMPLE BRANCHED TUBULAR



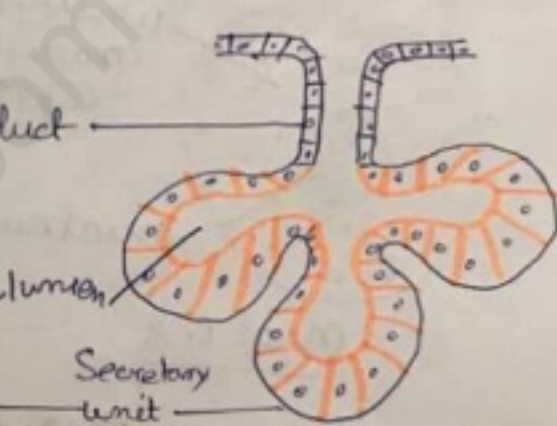

SIMPLE BRANCHED ALVEOLAR

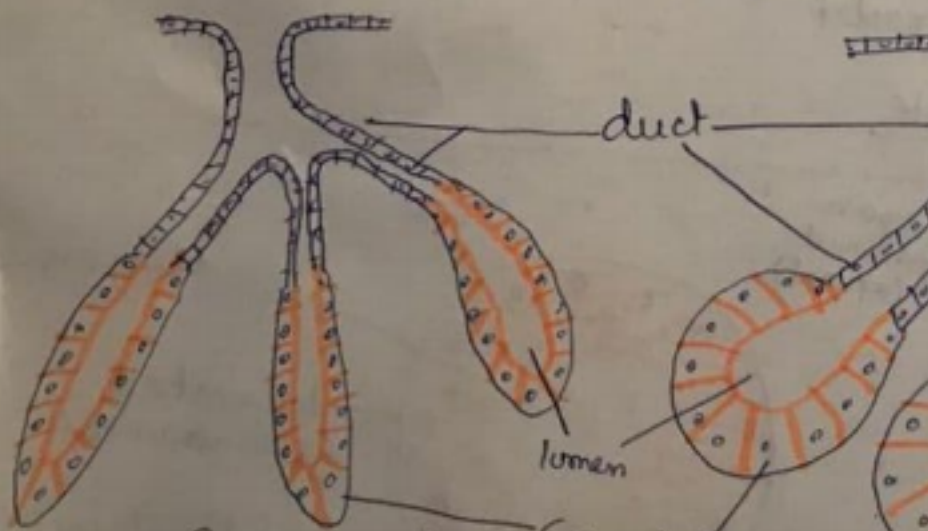

Compound Tubular



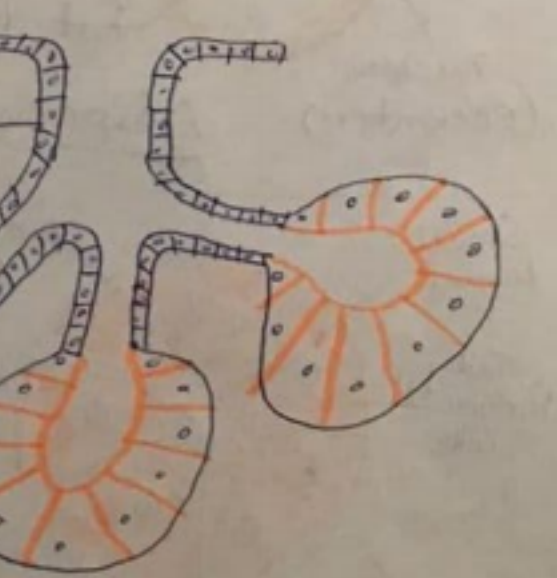

Compound Alveolar

CONNECTIVE TISSUE





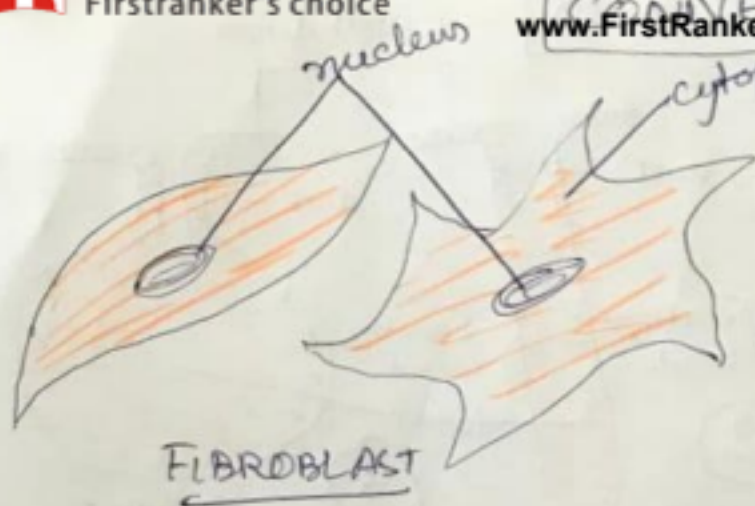

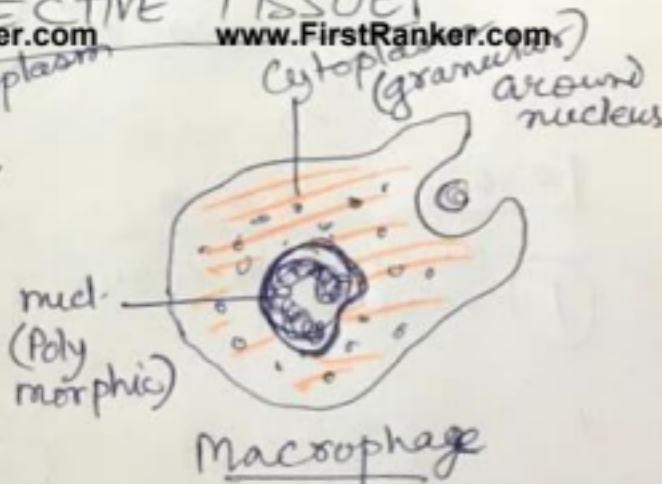

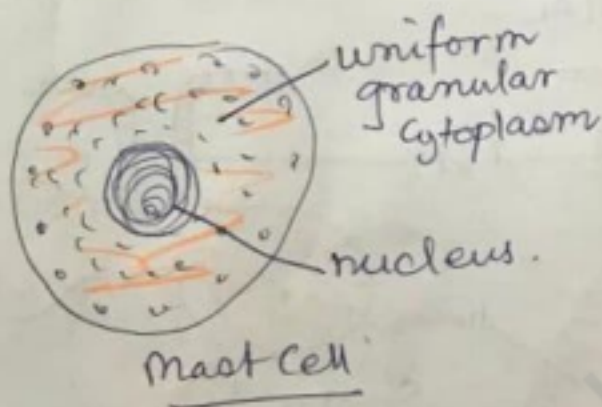

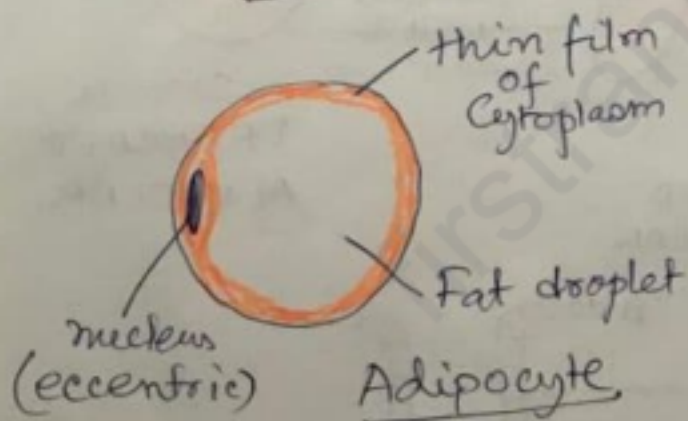

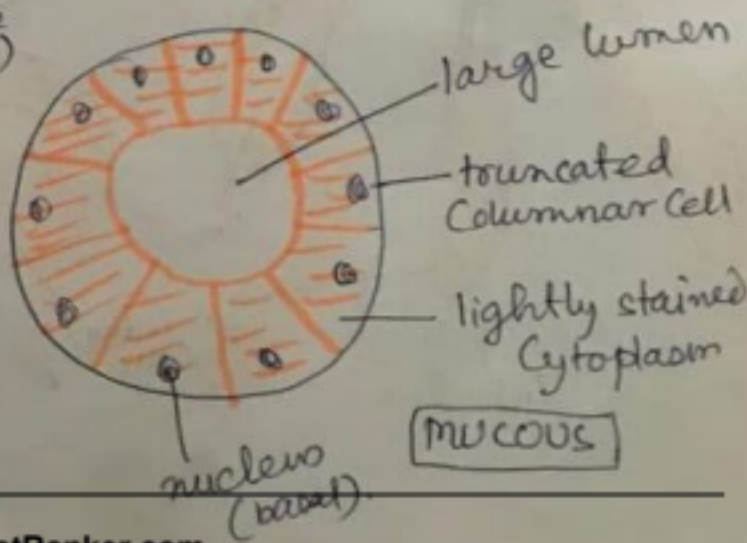

FirstRanker.com

FirstRanker's choice

www.FirstRanker.com

www.FirstRanker.com

FALLOPIAN TUBE

MESO
SALPINX
LIGAMENT

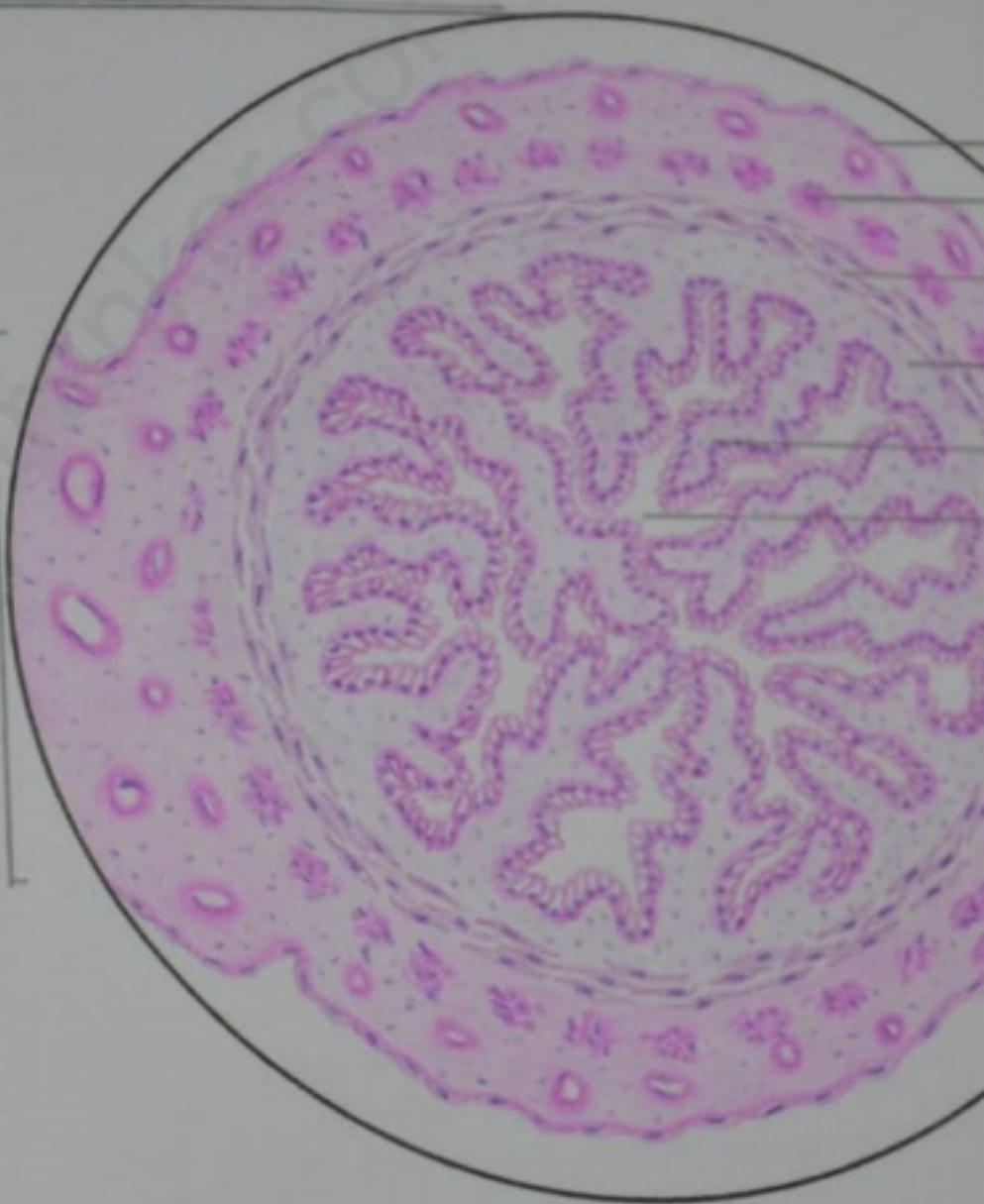

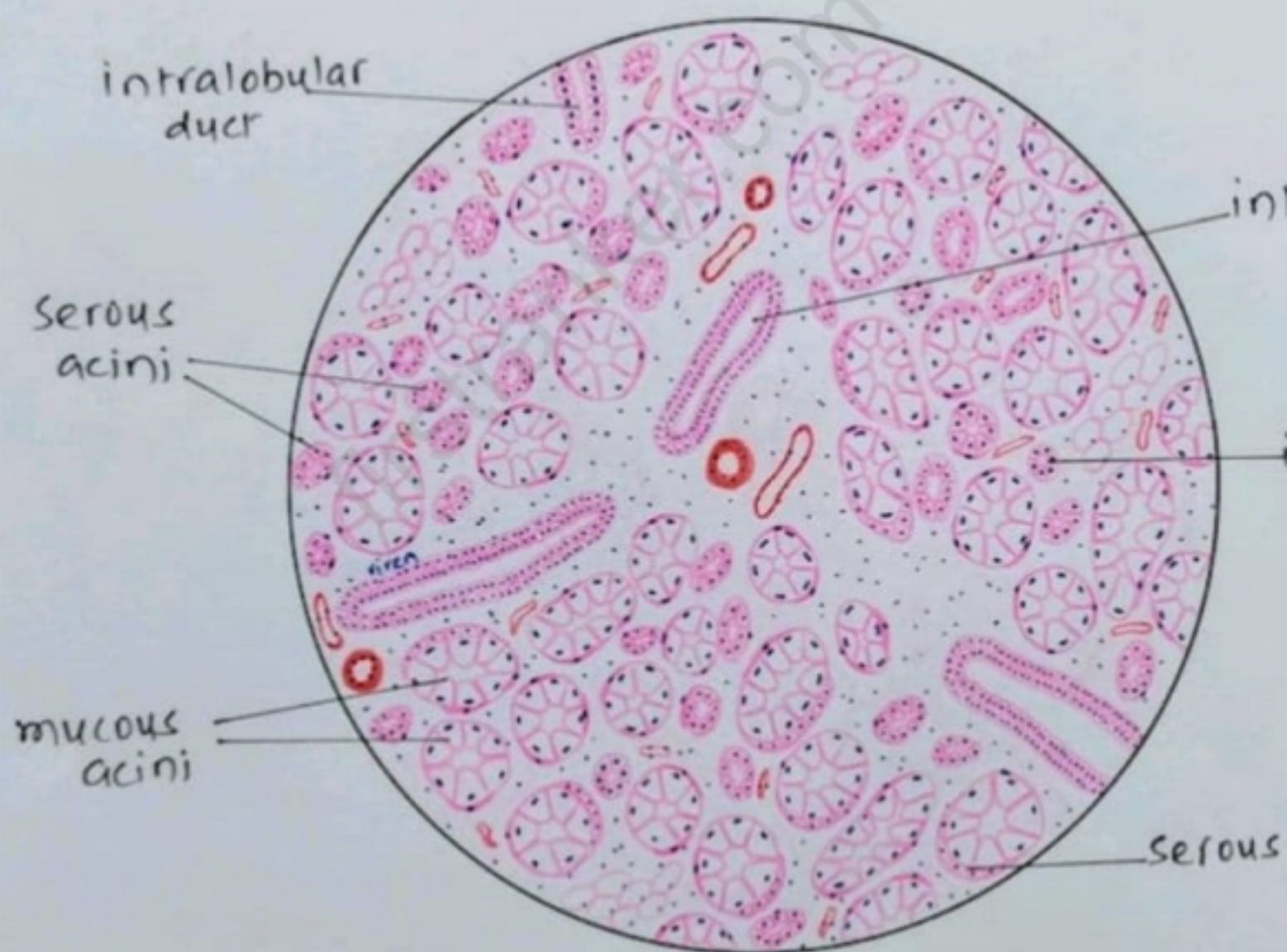

Sublingual gland



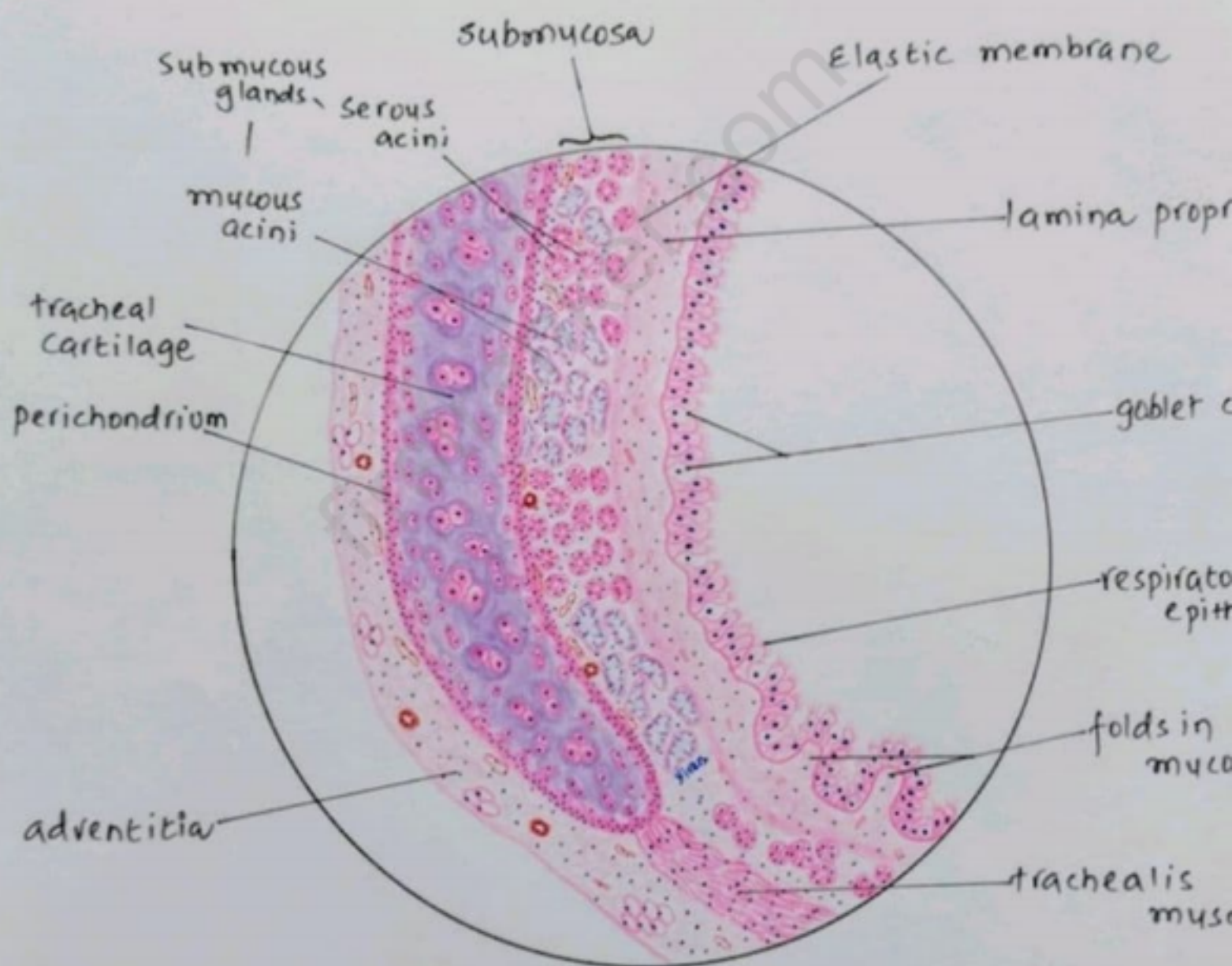

Trachea - transverse section





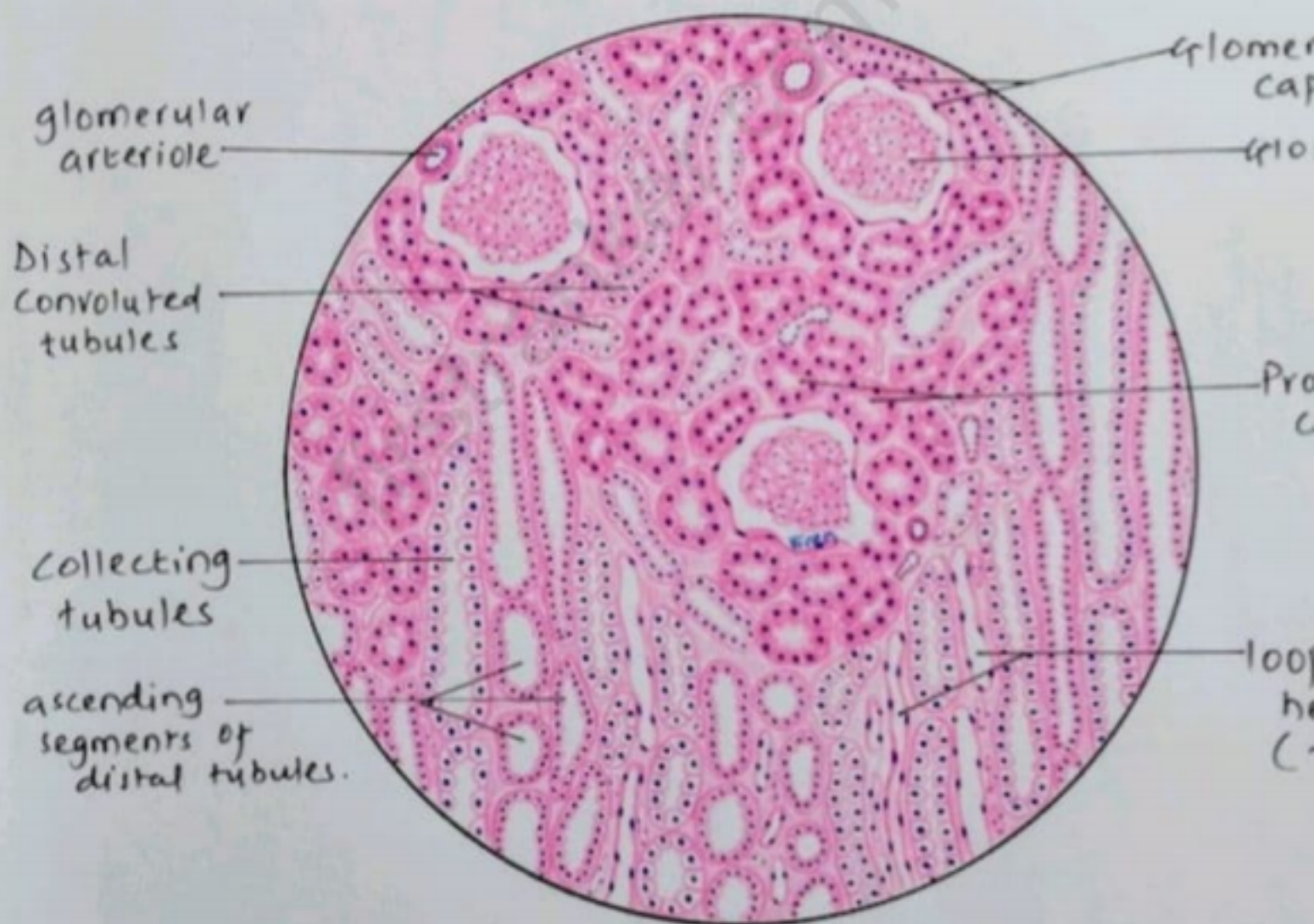

Kidney - Deep cortex &

Outer medulla



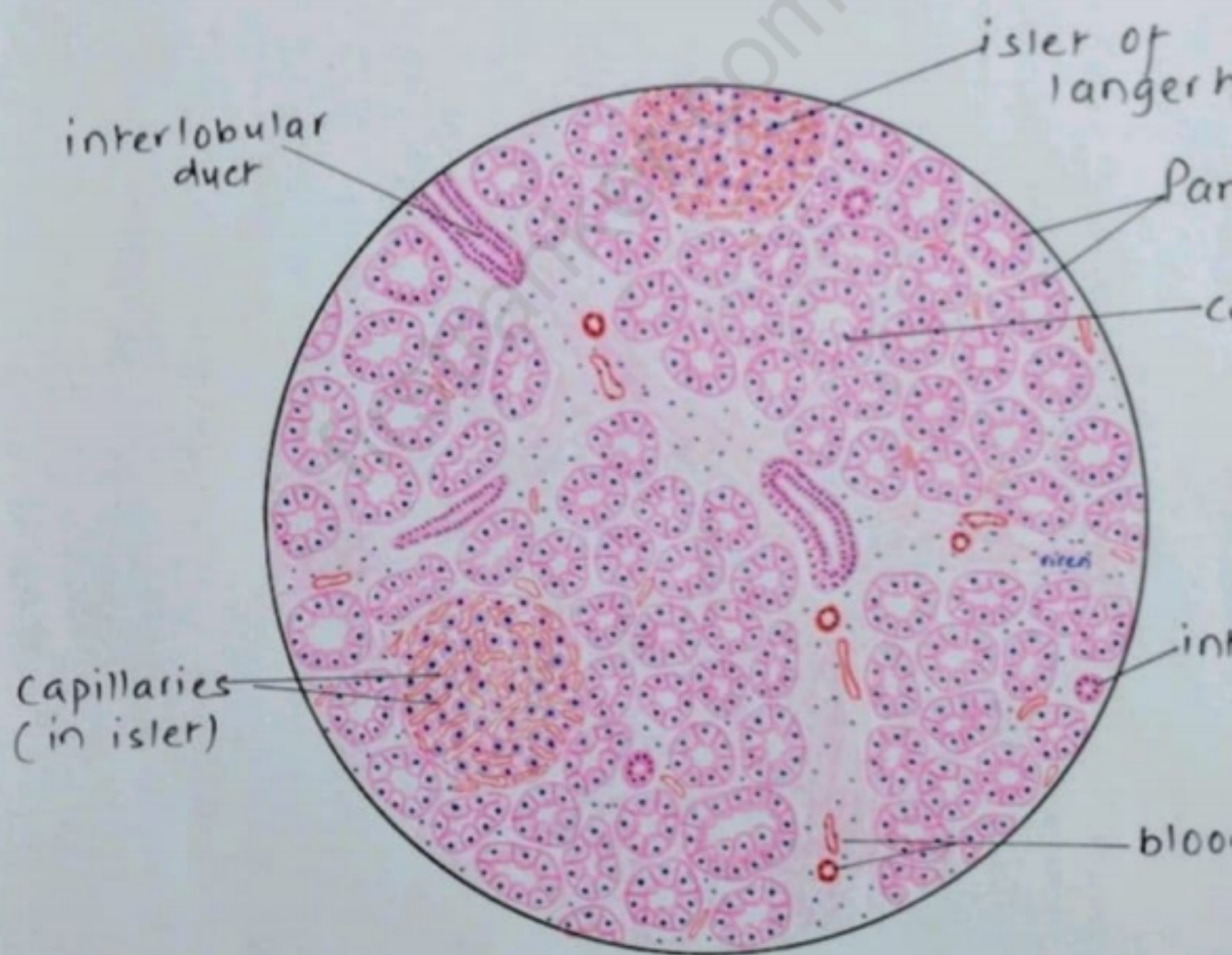

FirstRanker.com

FirstRanker's choice

www.FirstRanker.com

www.FirstRanker.com



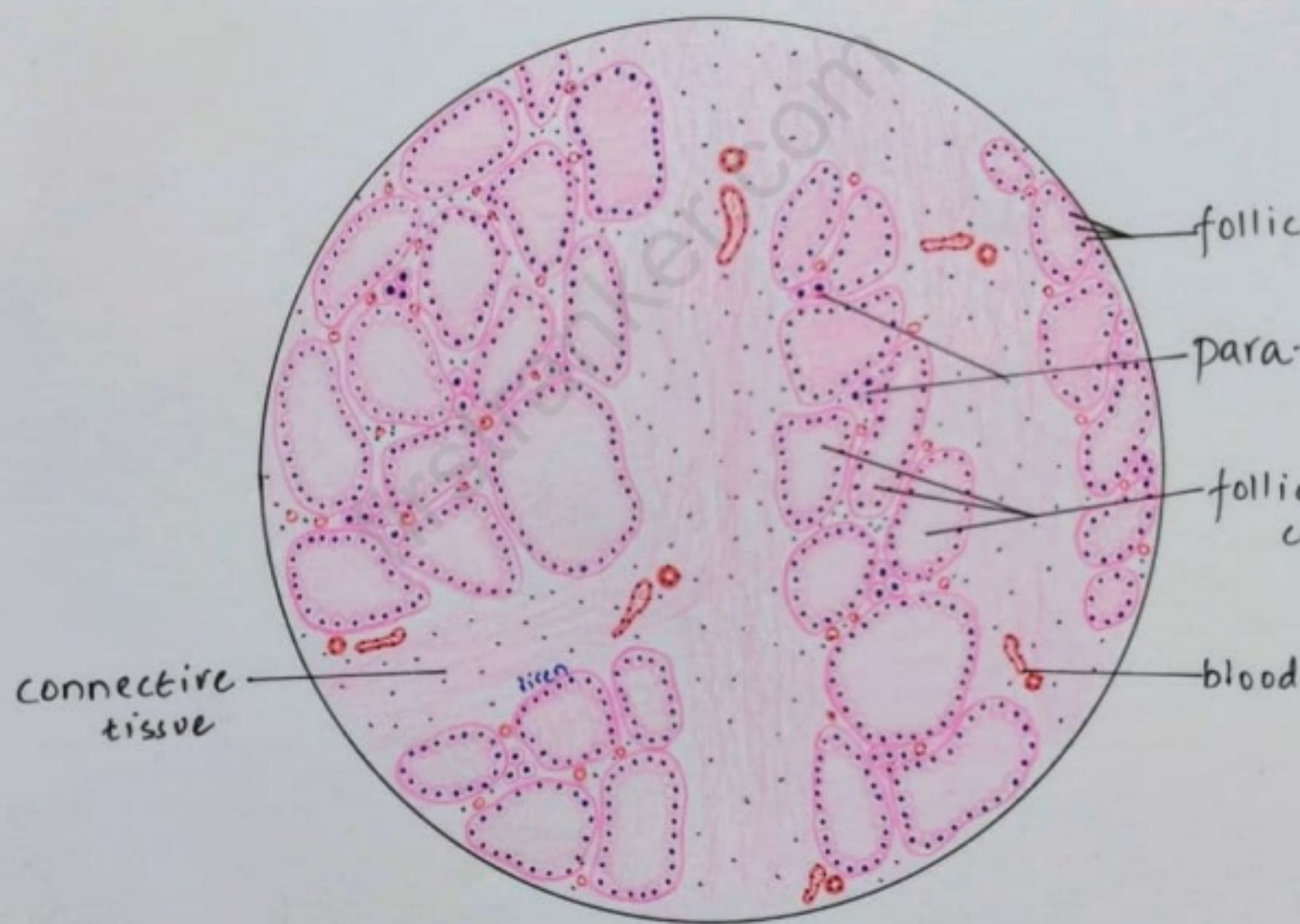

Thyroid gland

(low magnification)

www.FirstRanker.com



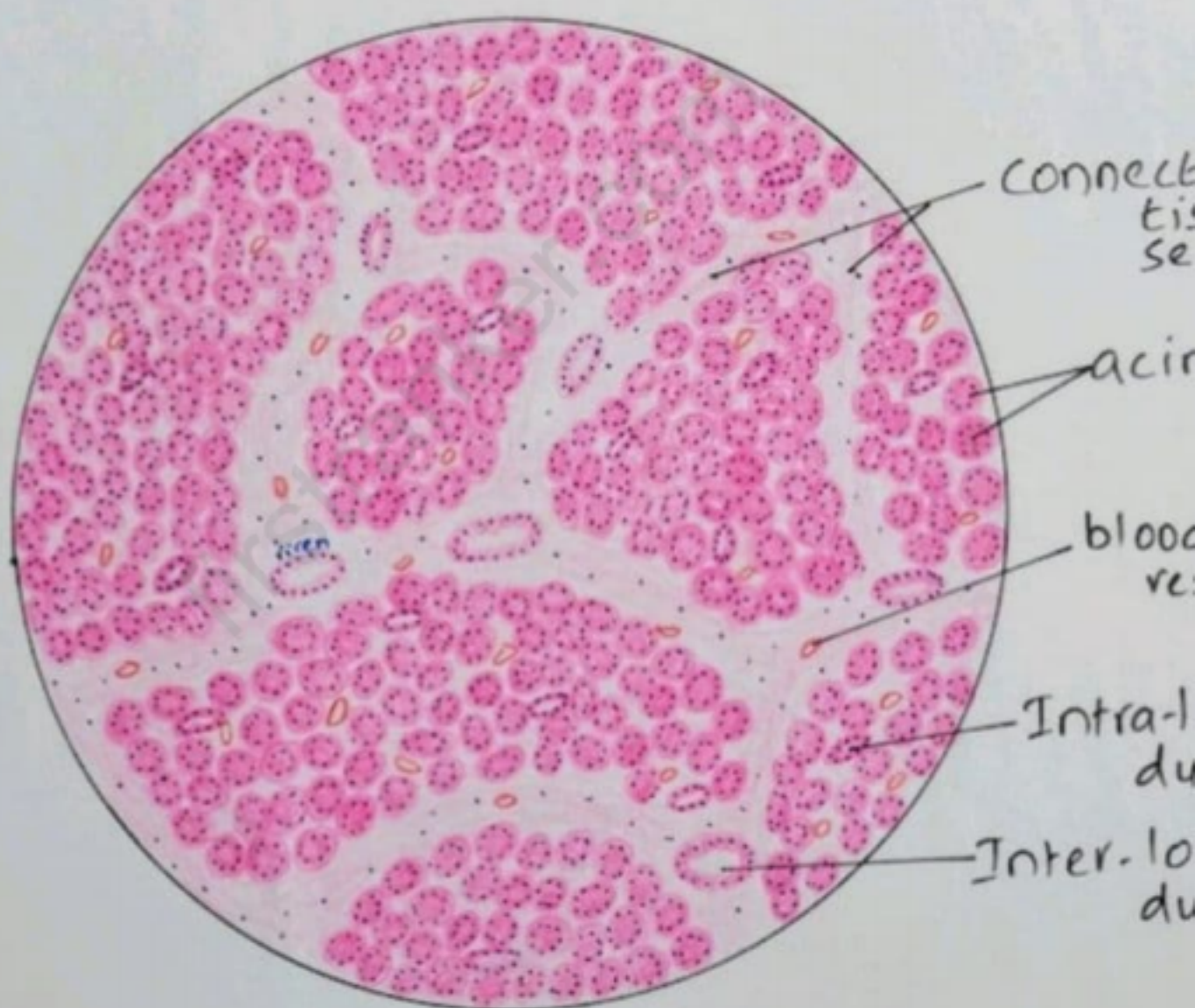

Serous gland - Parotid
(Low magnification)





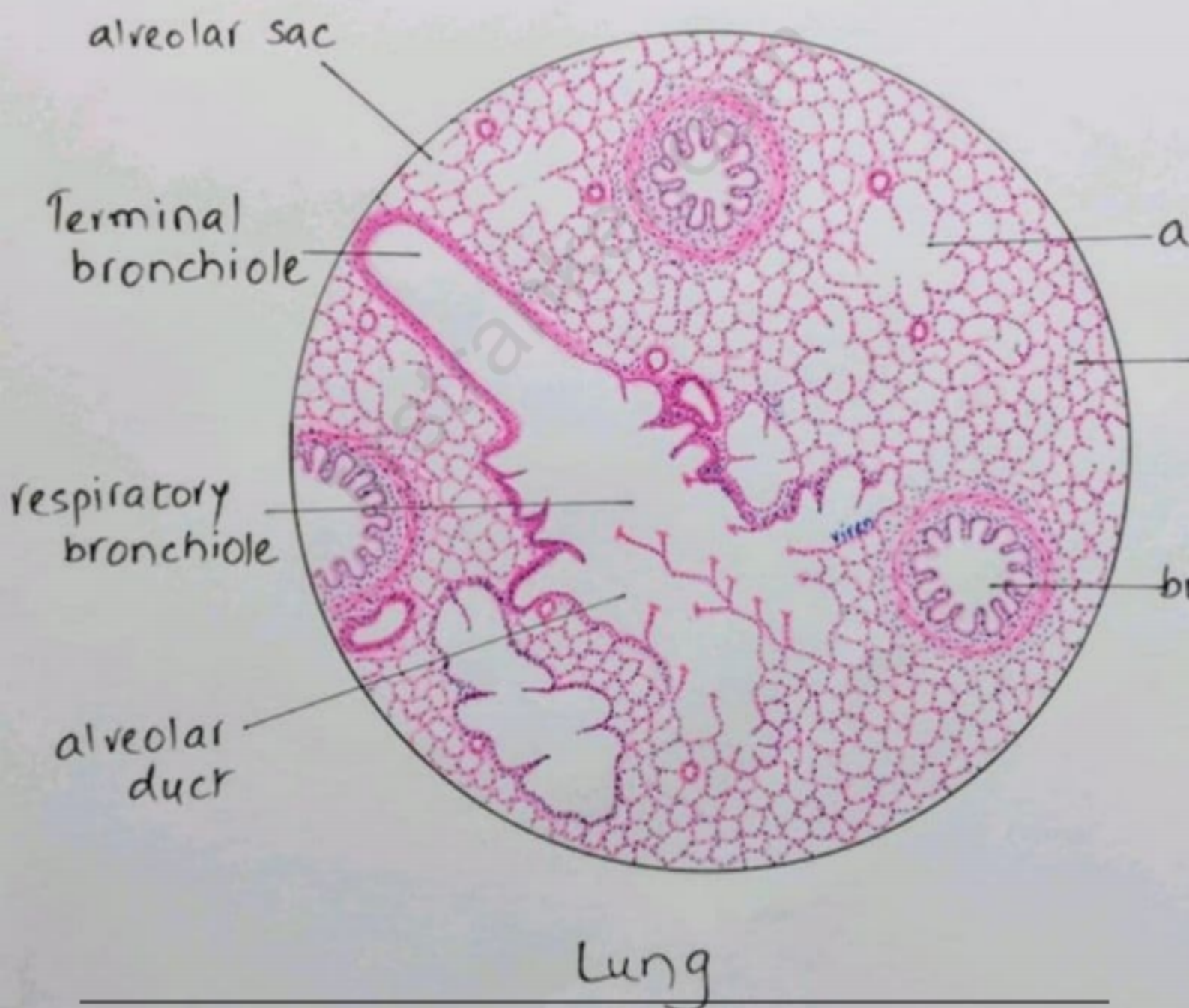

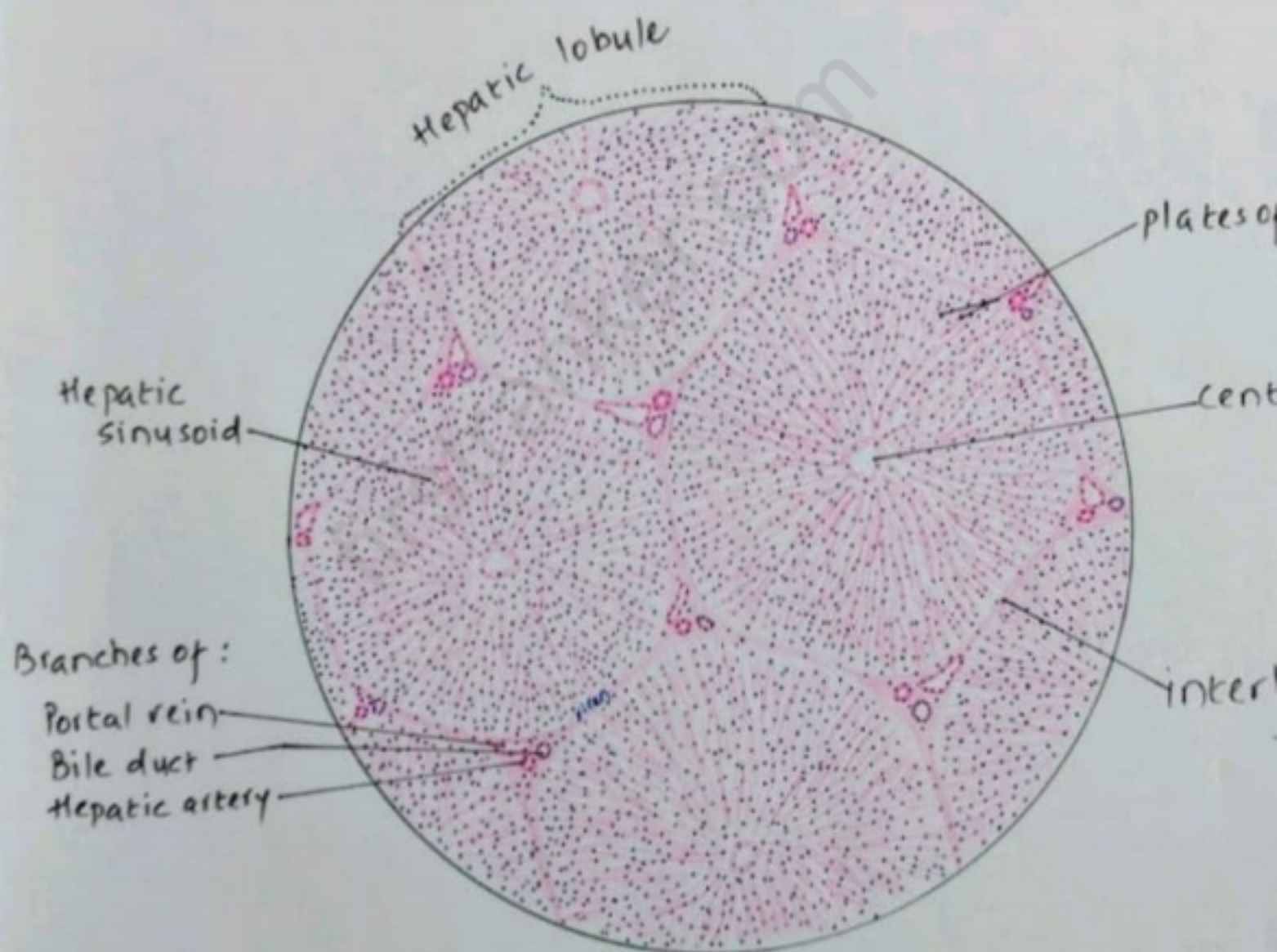

Liver

(transverse section)



FirstRanker.com

FirstRanker's choice

www.FirstRanker.com

www.FirstRanker.com

Testis



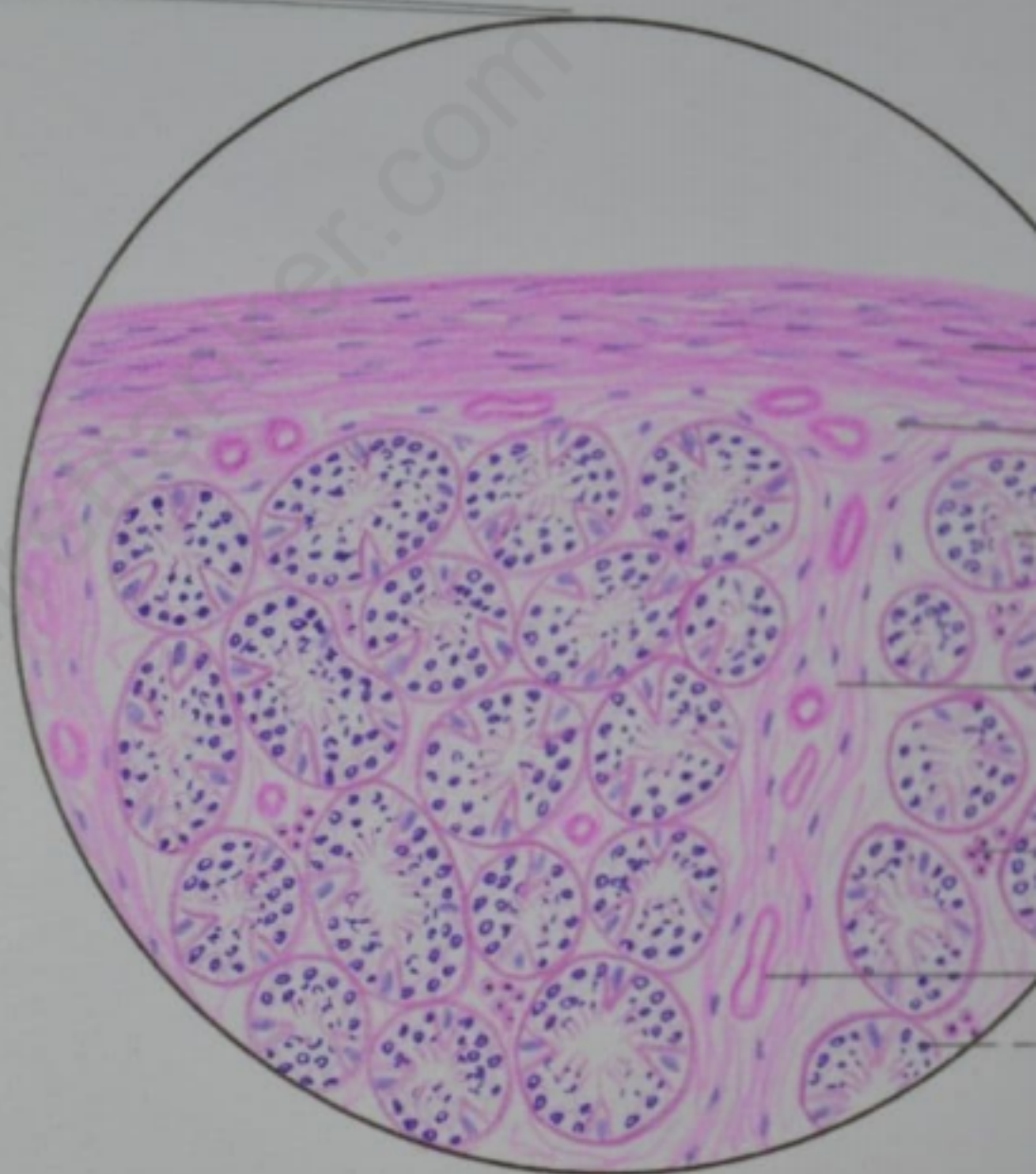

www.FirstRanker.com



FirstRanker.com

FirstRanker's choice

www.FirstRanker.com

www.FirstRanker.com

VAS DEFERENS



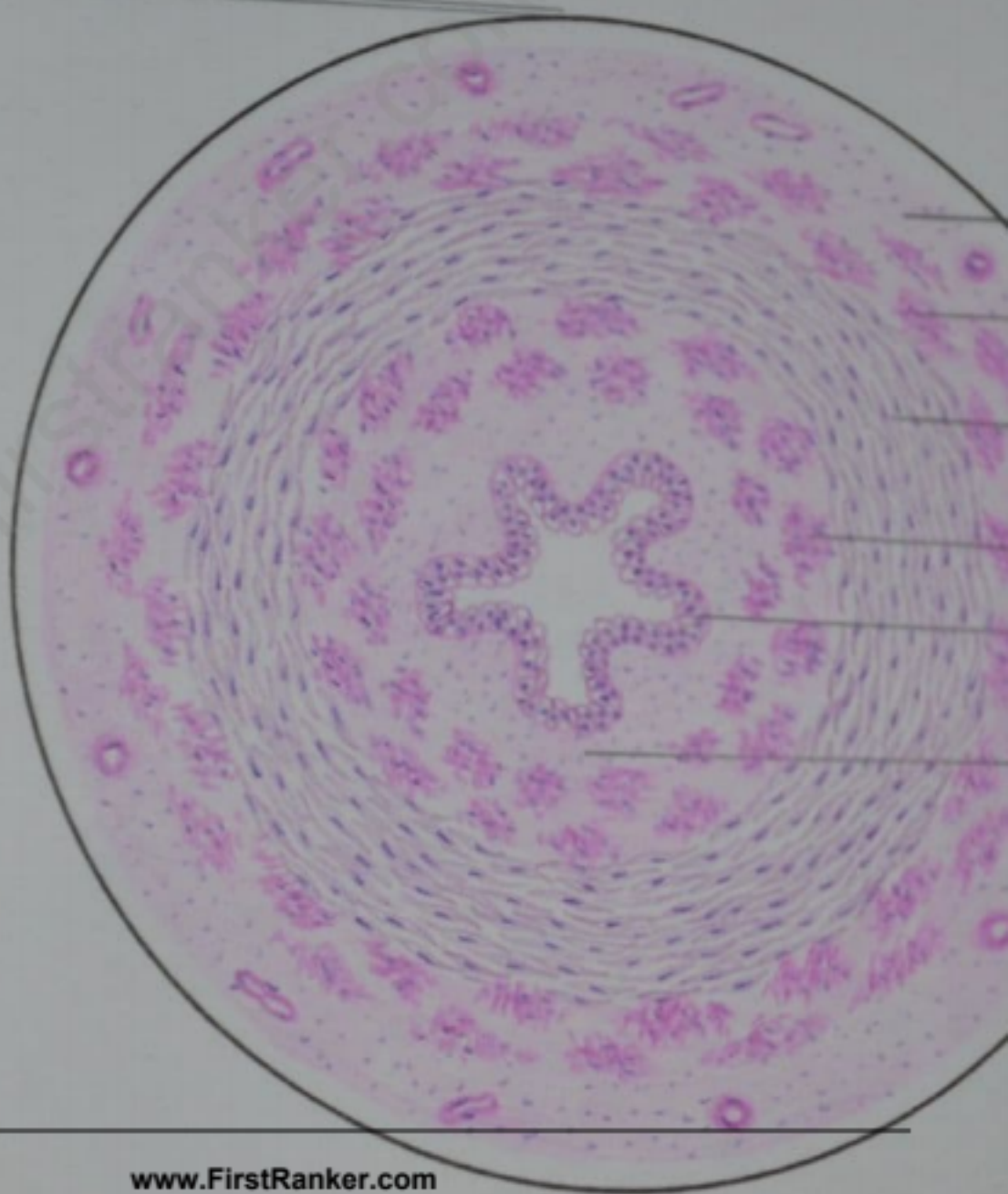

www.FirstRanker.com





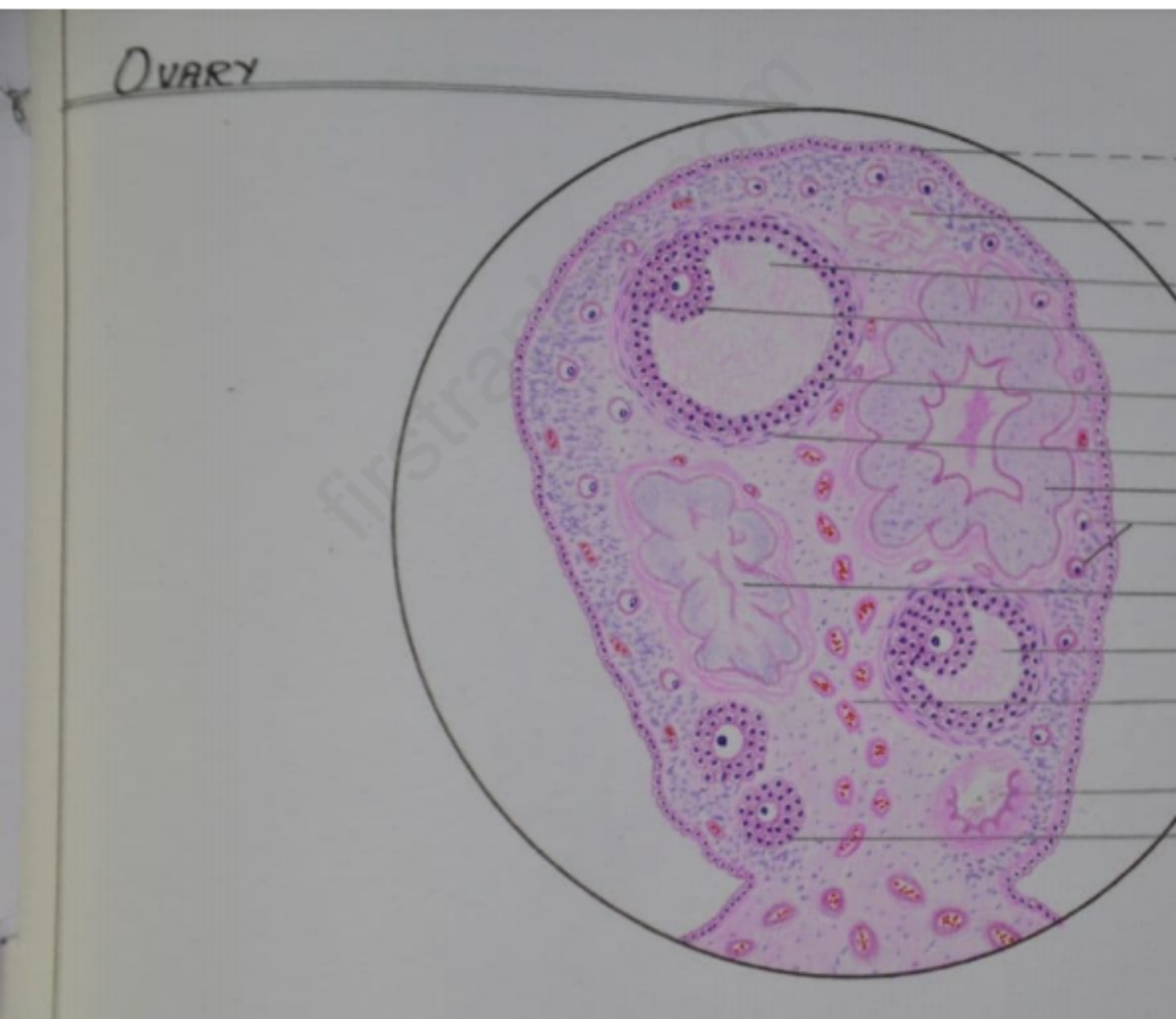

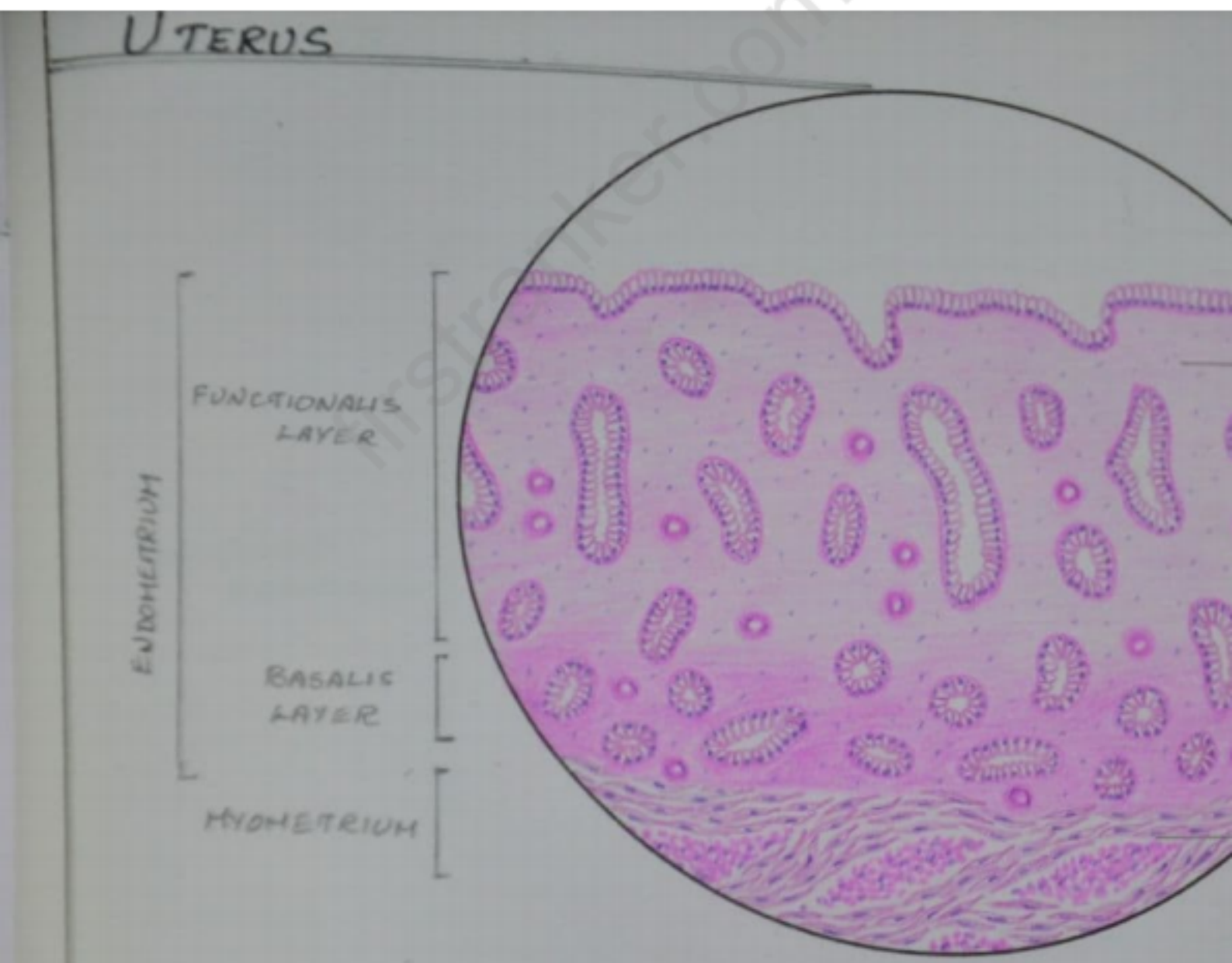

FirstRanker.com

FirstRanker's choice

www.FirstRanker.com

www.FirstRanker.com



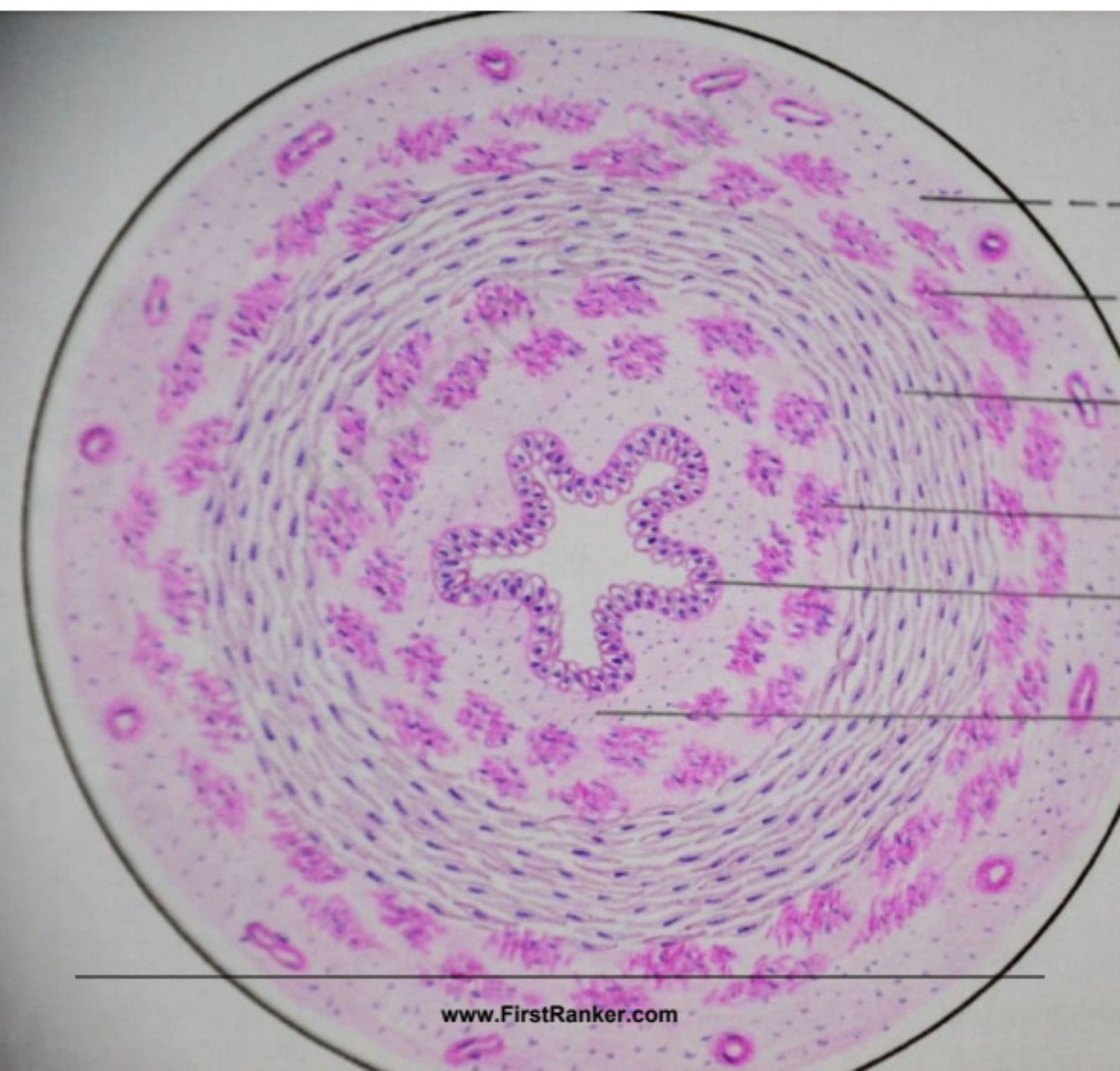

www.FirstRanker.com



FirstRanker.com

FirstRanker's choice

www.FirstRanker.com

www.FirstRanker.com

PROSTATE GLAND



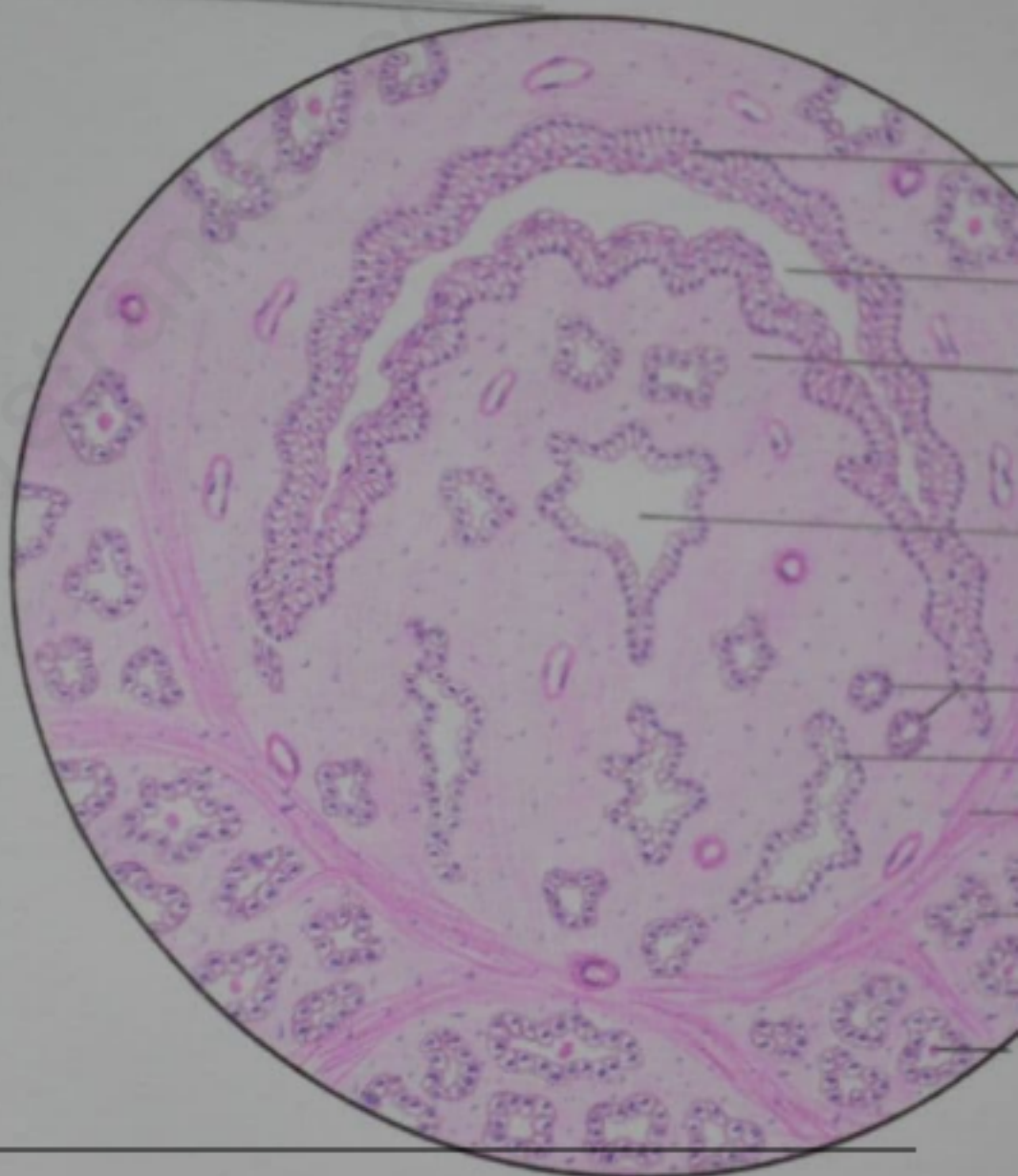

www.FirstRanker.com