

www.FirstRanker.com

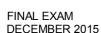

NATIONAL BOARD OF EXAMINATIONS

DERMATOLOGY, VENEREOLOGY AND LEPROSY

PAPER - IV

DVD/D/15/06/IV

Time : 3 hours Max. Marks : 100 Important instructions:

- Attempt all questions in order.
- Each question carries 10 marks.
- Read the question carefully and answer to the point neatly and legibly.
- Do not leave any blank pages between two answers.
- Indicate the question number correctly for the answer in the margin space.
- Answer all the parts of a single question together.
- Start the answer to a question on a fresh page or leave adequate space between two answers.
- Draw table/diagrams/flowcharts wherever appropriate.

Write short notes on:

b) Discuss one of the biosimilars used frequently in	6 4
	7
b) Enumerate the conditions where azathioprine is used in Dermatology.	3
Immune Reconstruction Syndrome: a) Mechanism. b) Clinical features. c) Management.	4 3 3
Recent advances related to management of: a) Hemangiomas. b) Atopic dermatitis.	5 5
a) Current controversies on 'fairness' creams. b) Anti-ageing procedures on face.	4 6
a) Role of Rituximab in Dermatology b) Non-cultured melanocyte transfer in vitiligo.	5 5
a) Vitiligo Impact Scale-22. b) Diagnostic clinical features of pentazocine induced ulcers.	6 4
b) What is the current prevalence of leprosy: (i) in the world (with year)	8
(ii) iii india (with year)	P.T.O.
	b) Discuss one of the biosimilars used frequently in Dermatology. a) What is "off label" use of an agent in Dermatology? b) Enumerate the conditions where azathioprine is used in Dermatology. Immune Reconstruction Syndrome: a) Mechanism. b) Clinical features. c) Management. Recent advances related to management of: a) Hemangiomas. b) Atopic dermatitis. a) Current controversies on 'fairness' creams. b) Anti-ageing procedures on face. a) Role of Rituximab in Dermatology b) Non-cultured melanocyte transfer in vitiligo. a) Vitiligo Impact Scale-22. b) Diagnostic clinical features of pentazocine induced ulcers. a) Current scenario of leprosy eradication programme in India. b) What is the current prevalence of leprosy:



www.FirstRanker.com

www.FirstRanker.com

FINAL EXAM DECEMBER 2015 NATIONAL BOARD OF EXAMINATIONS

	<u>DERMATOLOGY, VENEREOLOGY AND LEPROSY</u> PAPER – IV	
9.	a) Enumerate the newer anti-retroviral drugs. Discuss any two of these drugs.b) ATT in a patient with HIV.	6 4
10.	a) Platelet-rich plasma.b) Permanent fillers.c) Camouflage in vitiligo.	4 3 3

MMM.FirstRanker.com