LATERAL VENTRICLE & 3rd Ventricle

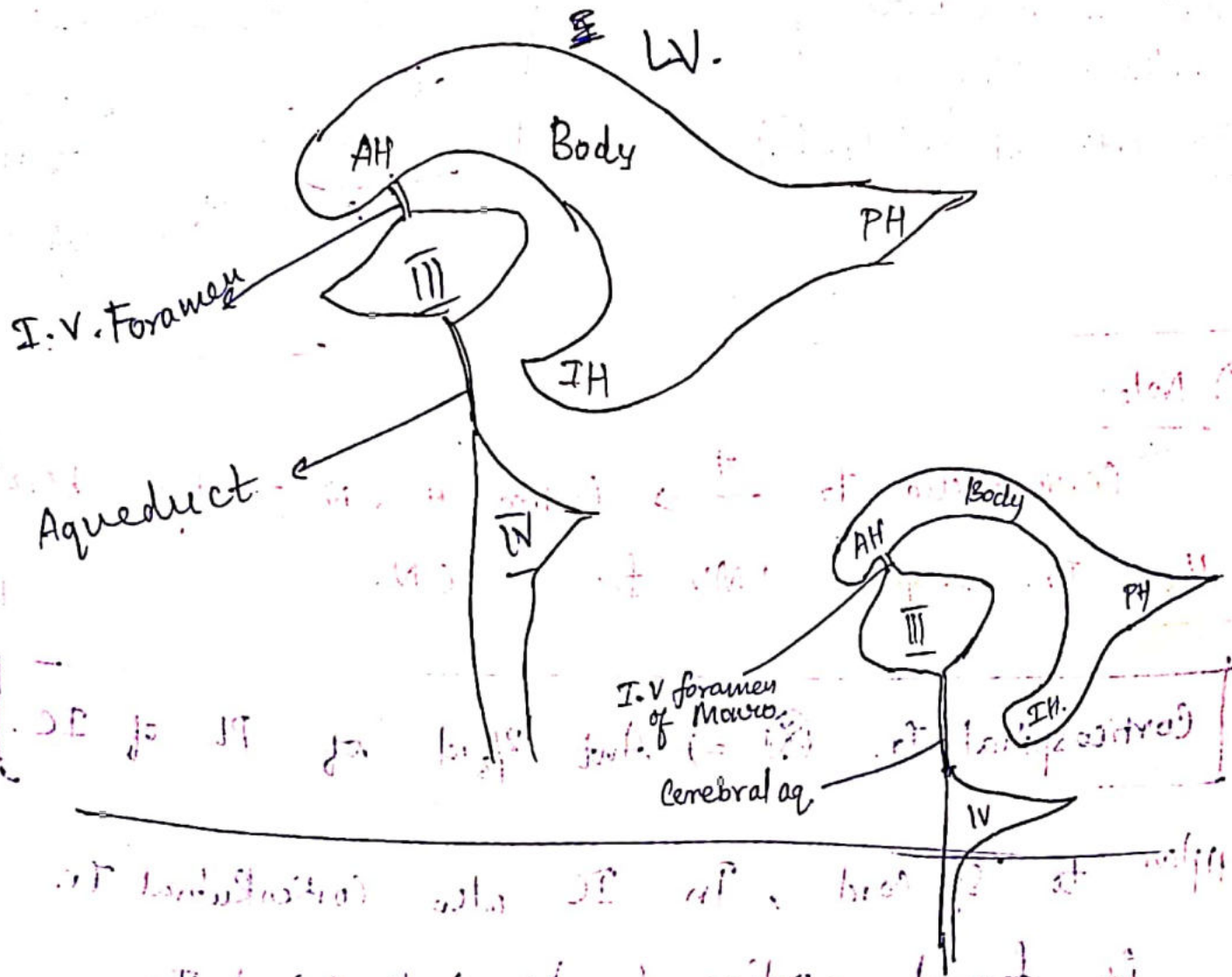

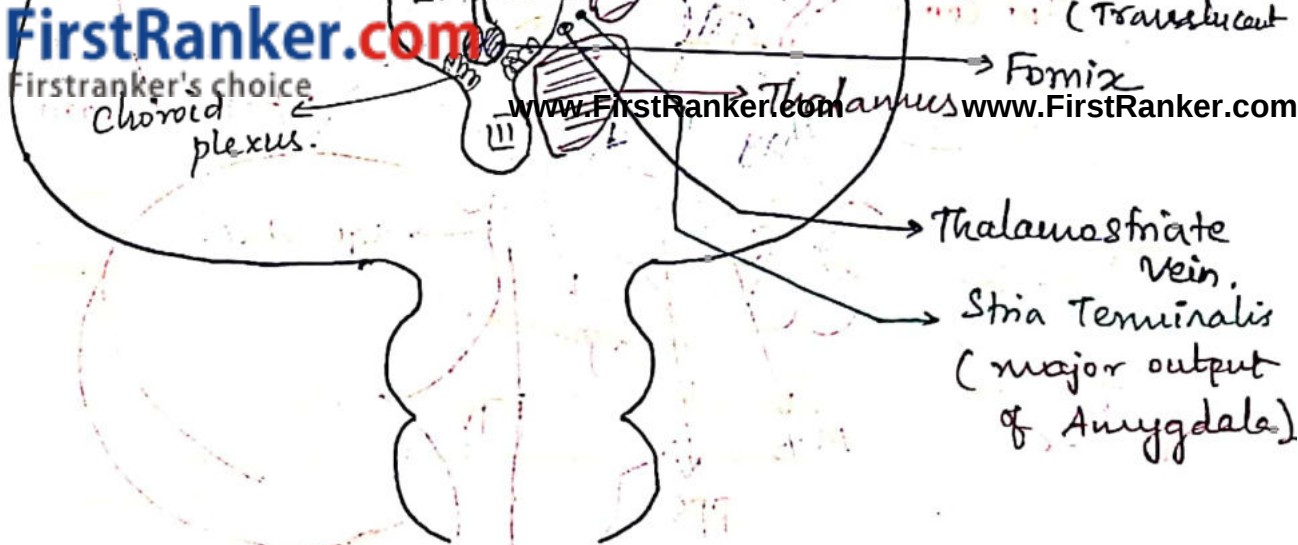

Roof $\rightarrow$ C.C. medial wall $\rightarrow$ Sep. Pellucidum

Floor $\rightarrow$ Caudate Nu., Thalamus, Thal. St. v., St. Terminalis & choroid plexus.

Lat. Ventricle (Coronal section).



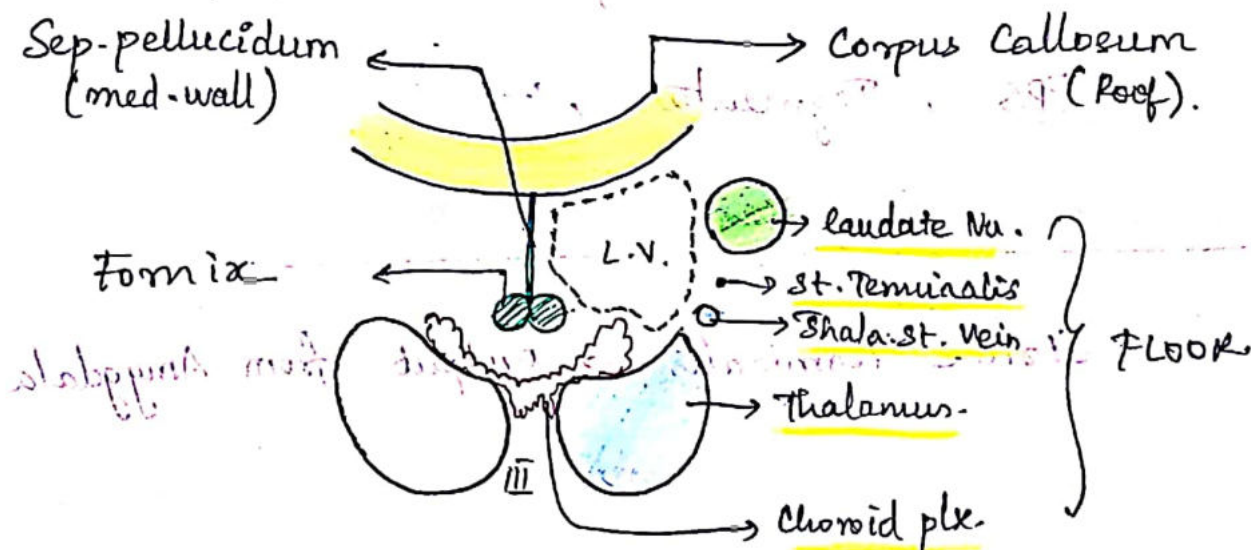

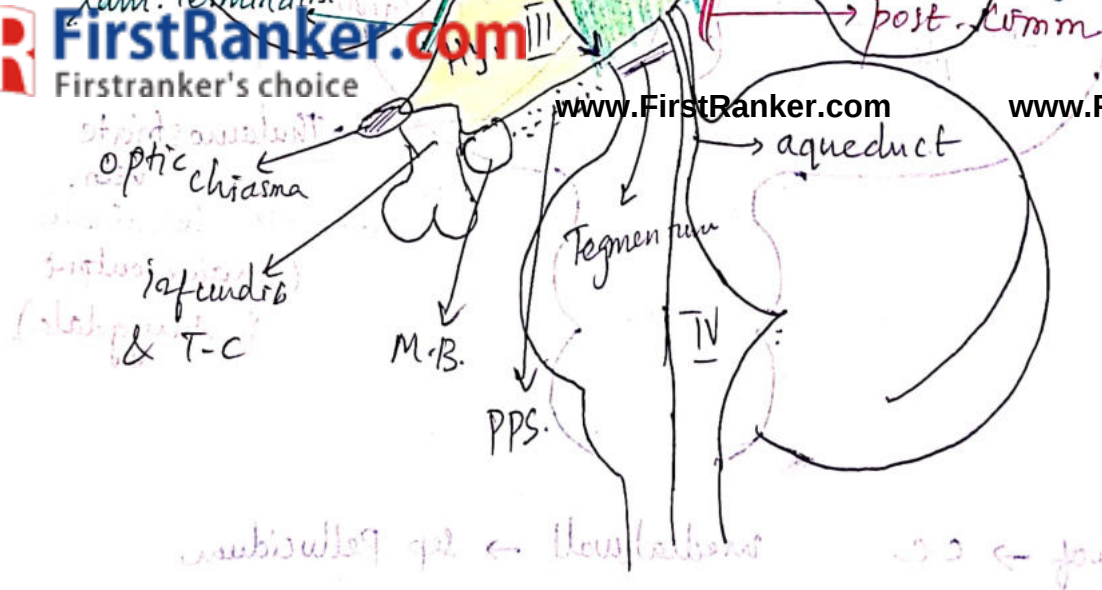

Floor of III V. $\equiv$ (Boundaries of IPF).

from A to P

Optic chiasma, Infundib & T.C., Mamm. Bodies,
PPS, Tegmentum, ...

Striae Terminalis $\rightarrow$ output from Amygdala



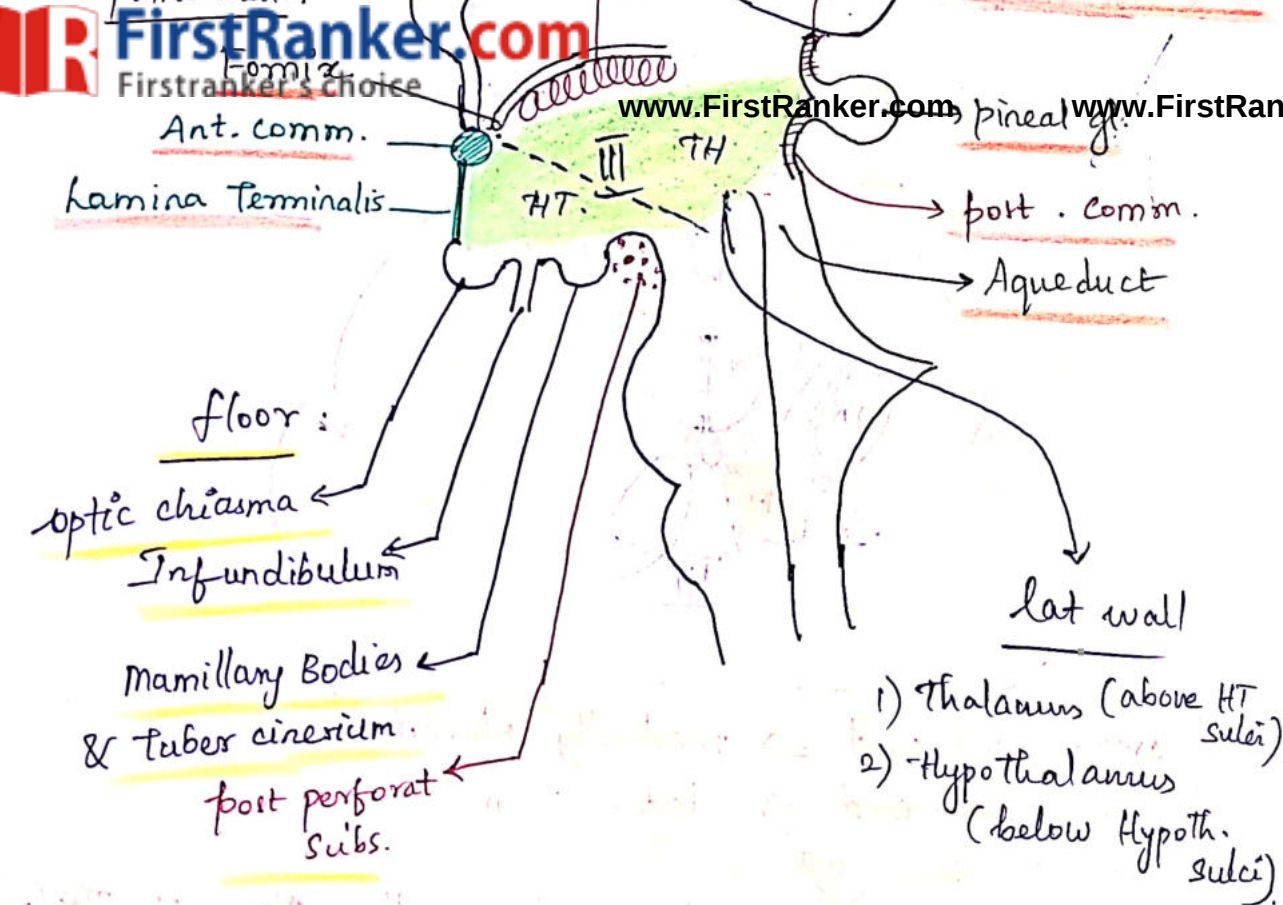

Hypothalamic sulci $\Rightarrow$ path thro' which CSF flow from **IV** to **III** & then into aqueduct & it is the landmark for I.V. foramen also.